

Are wall thickness channels defined by computed tomography predictive of isthmuses of postinfarction ventricular tachycardia?

Masateru Takigawa, Josselin Duchateau, Frederic Sacher, Ruairidh Martin, Konstantinos Vlachos, Takeshi Kitamura, Maxime Sermesant, Nicolas Cedilnik, Ghassen Cheniti, Antonio Frontera, et al.

▶ To cite this version:

Masateru Takigawa, Josselin Duchateau, Frederic Sacher, Ruairidh Martin, Konstantinos Vlachos, et al.. Are wall thickness channels defined by computed tomography predictive of isthmuses of postinfarction ventricular tachycardia?. Heart Rhythm, 2019, Heart Rhythm, 16 (11), pp.1661-1668. 10.1016/j.hrthm.2019.06.012 . hal-02181776

HAL Id: hal-02181776 https://inria.hal.science/hal-02181776

Submitted on 20 Jul 2022

HAL is a multi-disciplinary open access archive for the deposit and dissemination of scientific research documents, whether they are published or not. The documents may come from teaching and research institutions in France or abroad, or from public or private research centers. L'archive ouverte pluridisciplinaire **HAL**, est destinée au dépôt et à la diffusion de documents scientifiques de niveau recherche, publiés ou non, émanant des établissements d'enseignement et de recherche français ou étrangers, des laboratoires publics ou privés.



Distributed under a Creative Commons Attribution - NonCommercial 4.0 International License

1 Are wall thickness channels defined by computed tomography predictive of isthmuses of post-infarction 2 ventricular tachycardia? 3 4 5 Masateru Takigawa, MD^{*1,2}; Josselin Duchateau, MD^{*1}; Frederic Sacher, MD¹; Ruairidh Martin, MD^{1,3}; 6 Konstantinos Vlachos, MD1; Takeshi Kitamura, MD1; Maxime Sermesant, PhD; Nicolas Cedilnik, PhD; Ghassen 7 Cheniti, MD¹; Antonio Frontera, MD¹; Nathaniel Thompson, MD¹; Calire Martin, MD¹; Gregoire 8 Massoullie,MD¹;Felix Bourier,MD¹;Anna Lam,MD¹;Michael Wolf,MD¹;William Escande,MD¹;Clémentine 9 André, MD¹; Thomas Pambrun, MD¹; Arnaud Denis, MD¹; Nicolas Derval, MD¹; Meleze Hocini, MD¹; Michel 10 Haissaguerre,MD¹;Hubert Cochet,MD¹;Pierre Jais,MD¹ 11 12 Running Title: Relationship between CT-channel and VT-isthmus 13 14 ¹ Lyric institute, University of Bordeaux 15 ²Heart Rhythm Center, Tokyo Medical and Dental university 16 ³Institute of Genetic Medicine, Newcastle University, Newcastle-upon-Tyne 17 *Both authors are equally contributed to the study. 18 19 Address for correspondence: Masateru Takigawa 20 Service de Rythmologie, Hôpital Cardiologique du Haut Lévêque - (CHU) de Bordeaux, 21 Avenue de Magellan, 33604 Bordeaux-Pessac, France. 22 Phone/FAX:+330556795679 23 E-mail:teru.takigawa@gmail.com 24

25	5000words; 4 Tables; 3 Figures
26	
27	DISCLOSURE
28	Drs Haïssaguerre, Hocini, Jaïs and Sacher have received lecture fees from Biosense Webster and Abbott. Drs
29	Denis, Derval, Jaïs and Sacher received speaking honoraria and consulting fees from Boston Scientific. Others
30	have no conflict of interest to disclose.
31	
32	FUNDING
33	Dr Martin: Fellowship (FS/16/71/32487) from the British Heart Foundation.
34	This work was supported by l'Agence Nationale de la Recherche [ANR-10-IAHU-04/ANR-11-EQPX-0030],
35	and by the European Research Council [ERC n°715093]
36	
37	
38	Abstract
39	
40	Background: Wall thickness in post-MI scar is heterogenous, with channels of relatively preserved thickness
41	bordered by thinner scar.
42	
43	Objective: This study sought to determine whether 3D-reconstructed CT-channels correlate with
44	electrophysiological isthmuses during VT.
45	
46	Methods: We retrospectively studied 9 post-infarction patients (age 57±15 yrs, 1 female) with 10 complete
47	VT activation maps (CL 429+/-77ms) created using an high-resolution mapping. 3D-reconstructed wall

48	thickness maps from CT were merged with the activation map during sinus rhythm (SR) and VT. The
49	relationship between WT and electrophysiological characteristics was analyzed.
50	
51	Results : A total of 41 CT-channels were identified (median 4/pt), of median length 21.2mm (17.3-36.8mm),
52	width 9.0mm(6.7-16.5mm), and area 1.49cm ² (1.00-1.75cm ²). WT in the channel was significantly thicker in
53	the center than in the edge (median 2.4mm vs 1.5mm, P<0.0001). Of 3163 (2493-5960) mapping points in SR,
54	382(191-1115) LAVAs were identified. One patient had a maximal proportion of LAVAs in 3-4mm, three
55	patients in 2-3mm, two in 1-2mm, and two in 0-1mm. The VT-isthmuses of all 10 VTs corresponded with one
56	to four CT-channels. Twenty one of the 41 CT-channels (51.2%) corresponded to a VT-isthmus (entrance,
57	mid, or exit). Electrophysiological VT-isthmuses were more likely to be associated with CT-channels that
58	were longer [P=0.04, OR 1.05/mm], thinner (but not less than 1mm) [P=0.03, OR 0.36/mm], or parallel to the
59	mitral annulus [P=0.07, OR3.93].
60	
61	Conclusions: VT-isthmuses were always found in CT-channels (100% sensitivity), and half of CT-channels
62	hosted VT-isthmuses (PPV 51%). Longer and thinner (but >1mm) CT-channels were significantly associated
63	with VT-isthmuses.
64	
65	Keywords; ventricular tachycardia, contrast-enhanced multidetector computed tomography, high-resolution

mapping, wall thickness, isthmus, myocardial infarction, MUSIC

68 INTRODUCTION

70	Visualization of potentially arrhythmogenic substrate obtained by cardiac imaging before and during an
71	ablation procedure can help focus attention on culprit regions to treat ventricular tachycardia (VT).
72	Late gadolinium-enhanced cardiac magnetic resonance (CMR) is the reference technique for tissue
73	characterization and spatial extent, topography, transmurality and heterogeneity of myocardial scar. ^{1,2}
74	However, CMR-methods have substantial limitations in patients with VT in terms of availability,
75	reproducibility across vendors/sites, quality and safety in patients with ICDs. Moreover, the spatial resolution
76	of conventional CMR-methods (usually several millimeters) may be inadequate to accurately characterize
77	severely remodeled chronic infarcts. In contrast, multi-ditector computed tomography (MDCT) is more
78	readily available, highly reproducible across vendors/sites, less limited by ICDs, and has unparalleled spatial
79	resolution (about 500µm), and MDCT can accurately assess LV wall thickness (WT). ^{5,6} Wall thinning has
80	been shown to co-localize with voltage-defined scar (peak-to-peak bipolar amplitude $(1.5 \text{ mV})^7$, but to our
81	knowledge WT maps have not been directly compared to activation maps during VT. We hypothesized that
82	areas of severe thinning are indicative of denser scar acting as zones of conduction block, and that
83	VT-isthmuses would instead be observed in channels of relatively preserved thickness within scar. This study
84	aimed to characterize the relationship between WT channels derived from MDCT and VT-isthmuses as
85	defined by high density activation mapping.

87 METHODS

88

89 Patient Selection

90 Of 30 consecutive patients who underwent catheter ablation for post-myocardial infarction, VT using the 91 OrionTM multipolar basket catheter and the RhythmiaTM system (Boston Scientific, Marlborough, MA, USA), 92 9 patients with complete VT activation maps which covers an entire cycle length (CL) were included. All 93 patients had episodes of repetitive, sustained VT requiring external cardioversion or ICD interventions. The 94 research was approved by local ethics committees. Prior written informed consent to participate was obtained 95 from all participants, according to institutional guidelines.

96 Image Acquisition

97 Contrast-enhanced MDCT was performed with a 2×192 detector dual-source scanner (Somatom Force,

98 Siemens Healthcare, Forchheim, Germany), 1 to 3 days prior to the ablation procedure. Images were acquired

99 in mid-diastole using prospective ECG-triggering during an expiratory breath-hold, with tube voltage and

100 current adapted to patient morphology. Acquisition was performed in the arterial phase after the injection of a

- 101 dual-phase bolus of iodinated contrast agent, i.e. 60mL of 100% contrast at the rate of 5 ml/s, followed by
- 102 80mL of 50/50% contrast/saline at the same rate.

103 Image Segmentation

104 Image processing was performed by 2 trained technicians using the MUSIC platform (Liryc, Université de

105 Bordeaux, Bordeaux & INRIA, Sophia Antipolis, France), as described previously⁸⁻¹¹. Briefly, the cardiac

106 chambers, ventricular epicardium, ascending aorta, and coronary sinus (CS) were segmented

107 semi-automatically⁹, and ventricular endocardium automatically. WT was automatically computed from endo-

- 108 and epicardial contours. We used 5-mm as a cutoff for significant myocardial thinning based on previously
- 109 reported MDCT values of WT in a healthy population¹¹. A 3-dimensional patient-specific model comprising
- all anatomical information was generated and exported in Matlab (The Mathworks, Inc., Nattick, MA) for
- 111 subsequent post-hoc integration with electroanatomical geometries.
- 112 Electrophysiological Study

113 Electrophysiological studies were performed blinded from MDCT results. A 5-French decapolar and 114 quadripolar catheter were placed in the CS and the right ventricle (RV), respectively. The LV endocardium 115 was accessed using a transseptal approach. Pericardial access was obtained via a percutaneous subxiphoid 116 puncture if required^{12,13}. A voltage map was acquired with Rhythmia during both sinus rhythm (SR) and 117 induced VT with the support of a steerable long sheath (Agilis, St Jude Medical, Saint-Paul, MN, USA). 118 Activation maps were created using the standard beat acceptance criteria (automatic) based on (i) CL variation 119 (ii) ECG QRS mophology, (iii) catheter motion (iv) electrogram stability (v) catheter tracking quality, and (vi) 120 respiration gating. The confidence mask parameter was nominally set at 0.03mV, which was manually lowered to be as close as possible to the noise threshold, to allow visualization of the entire circuit.^{14,15} In SR, 121 122 all points within 2mm of the surface were analyzed, and local abnormal ventricular activities (LAVAs) were 123 manually annotated in areas with coexisting LAVA and far-field activity. Areas of scar and dense scar were 124 defined as <0.8 and <0.2 mV.^{16,17} VT inducibility was assessed with 2 drive trains (600 and 400ms) with up to 3 extrastimuli decremented to 200ms (or ventricular refractory period) from the RV apex after the creation of 125 126 the activation map during SR. After the induction of VT, sustained VT was mapped and ablation was 127 performed with the guidance of conventional activation and entrainment mapping. Regardless of VT 128 termination with ablation, LAVA ablation was always subsequently performed with the endpoint of LAVA 129 elimination.¹³ Radiofrequency energy was delivered using an irrigated 3.5-mm-tip ablation catheter 130 (Thermocool® SF catheter, Biosense Webster, Diamond Bar, CA), with a power of 35–50W endocardially 131 and 25–35W epicardially. Where LAVA could be discerned to follow a distinct activation sequence on EAM, 132 the earliest signals were targeted first. After ablation, the areas previously displaying LAVA were remapped. 133 In the presence of residual LAVA, further radiofrequency ablation was performed. At the end of the procedure, 134 induction of VT was repeated with programmed stimulation using the same protocol as before ablation. 135 Post-hoc analysis The 3D- EAM was merged on the MDCT geometries on the RhythmiaTM system (Boston Scientific, 136 137 Marlborough, MA) using identifiable anatomic reference points (Superior vena cava, inferior vena cava, left

138 atrium, CS, aortic root, LV apex, and mitral annulus (MA) [3, 6, 9, and 12 o'clock]) to align both surfaces

139 (Figure 1). The analyses were then performed using custom-built software in Matlab (The Mathworks, Inc.,

- 140 Nattick, MA). On MDCT data, a CT-channel was defined according to the following 3 criteria, as shown in141 Figure 2.
- 142 1. Abnormal thickness (<5 mm)
- 143 2. Thickness on both edges thinner than that inside the channel.
- 144 3. Length longer than width.
- 145 CT-channels were identified by a consensus of blinded analyses by 3 trained physicians (one radiologist and
- 146 two electrophysiologists). The contours of each CT-channel were traced on the CT geometry.
- 147 On electroanatomical maps, a VT-isthmus was defined as follows.
- 148 1. Regions sequentially activated during the diastolic phase of VT
- 149 2. Confirmed by entrainment pacing¹⁸ or direct termination during ablation on the site with the diastolic
 potentials.
- 151 Additionally, the VT-isthmus was divided into three portions based on the local activation time in the
- activation map in the present study; the first third of the diastolic phase is referred to as the entrance (early
- 153 diastolic phase), the second third as the central isthmus (mid-diastolic phase), and the last third as the exit (late
- 154 diastolic phase). Is thmuses and nearby edge zone areas were manually traced on the EAM geometry.
- 155 After registration, SR and VT maps, including electrophysiological isthmus segmentations, were projected on
- 156 the CT geometry using a nearest-neighbor approach. This allowed automated comparison between
- 157 electrophysiological findings and wall thickness measurements. Wall thickness and isthmus areas were
- 158 directly compared with LAVA distributions. The spatial correlation between electrophysiological isthmuses
- and CT-channels was analyzed.

160 Statistical Analysis

- 161 Categorical data were expressed as numbers and percentages. Continuous data for normally distributed
- 162 variables were expressed as mean±SD and non-normally distributed data as median (25th-75th percentiles).
- 163 Comparisons were performed with, Student's t test or Kruskal-Wallis analysis. Logistic regression analysis

- 164 was performed to elucidate the factors predictive of CT-channels associated with VT-isthmuses. All tests were
- 165 2-tailed, and a P value of <0.05 was considered statistically significant.
- 166
- 167 **RESULTS**
- 168

169 Patient characteristics and characteristics of CT-channels

- 170 The baseline characteristics of the 9 patients and CT-channel characteristics are shown in Table 1 and 2,
- 171 respectively. Median thickness was 2.4[2.1-3.5] mm inside CT-channels, and 1.6[0.9-2.2] mm on their edges
- 172 (P<0.0001). No channel was identified in regions thinner than 1mm and no edge region was identified in
- 173 regions thicker than 4mm.

174 VT Activation mapping and ablation

175	The characteristics of VT activation maps are shown in Table 3. VT was induced in all patients. In total, 32
176	different VTs (median 4 per patient) were observed, of which complete activation maps were acquired in 10
177	(mean CL=429+/-77ms). In one patient (Pt-7), epicardial mapping was performed with a VT-isthmus, since
178	neither diastolic potentials during VT nor LAVAs during SR were observed endocardially. Median length and
179	width of VT-isthmuses measured on the 3D-EAM were 38+/-15mm. All VTs were terminated by ablation or
180	mechanically terminated on the VT-isthmus except for one, which was overdrive-paced due to poor
181	hemodynamic tolerance. Complete LAVA elimination was not achieved in 1/9 (11.1%) patient because of an

182 extensive LAVA distribution. Mean procedure and ablation times were 280±48 min and 57±18 minutes,

183 respectively.

184 CT-thickness vs LAVA in SR

- 185 All but one patients (incessant VT) had a voltage map during the sinus rhythm prior to VT induction and
- ablation. In a total of 35217 points, 1070(3.0%), 4164(11.8%), 4615(13.1%), 4277(12.1%), 3173(9.0%), and
- 187 17918(50.9%) points were distributed in WT:0-1mm, WT:1-2mm, WT:2-3mm, WT:3-4mm, WT:4-5mm area,
- and normal thickness (WT>5mm) area, respectively; out of these points, 336 (31.6%), 1113 (26.7%), 1358
- 189 (29.4%), 957 (22.4%), 475 (15.0%), and 922 (5.1%) showed LAVA potentials, respectively. One patient had a
- 190 maximal proportion of LAVAs in 3-4mm, three patients in 2-3mm, two in 1-2mm, and two in 0-1mm.
- 191 CT-thickness channels vs. VT-isthmuses
- 192 Of the 10 VTs in which the VT circuit was fully characterized by activation mapping covering an entire CL,
- all VT-isthmuses co-localized with CT-channels. Out of the 41 CT-channels identified in the population,
- 194 21(51.2%) contained diastolic potentials during VT, including 13(31.7%) with mid-diastolic potentials. These
- electrical VT-isthmuses went through a single CT-channel in 3(30%) VTs, 2 CT-channels in 2(20%), 3
- 196 CT-channels in 3(30.0%), and 4 CT-channels in 2(20.0%) (Supplemental table 1). Therefore, channels defined
- 197 by CT predict involvement in a critical part of the VT circuit with a sensitivity of 100% and a positive
- 198 predictive value of 51.2% (Supplemental table 2).
- 199 WT at the center of CT-channels was always above 1mm (Supplemental Figure 1A). WT on CT-channel
- 200 edges was always less than 4mm (Supplemental Figure 1B). Examples of CT-channels containing diastolic

201	activity during VT are shown in Figure 3A/Video 1 and Figure 3B/Video 2. Table 4 compares the CT-channel
202	characteristics between those hosting diastolic activation during VT and those that did not. Univariate analysis
203	identified three significant morphological predictors of diastolic activation during VT, two of which remained
204	independent predictors on the multivariate analysis: longer CT-channels (P=0.04, OR 1.05(1.00-1.10)),
205	thinner (but>1mm) CT-channels (P=0.03, OR 0.36(0.14-0.90)). CT-channels parallel to the MA was weakly
206	associated (P=0.07, OR 3.93(0.89-17.42)). A WT at CT-channel center of 1-4mm and a length >2cm
207	predicted an electrophysiological VT-isthmus with 86% sensitivity and 60% specificity. CT-channels
208	implicated in VT also had a higher proportion of LAVA, although the difference did not reach statistical
209	significance (P=0.09).
210	Outcome during follow-up
211	During a mean follow-up of 19.7±15.5 months, 2 patients had VT recurrence (Pt-3 and Pt-6). In the Pt-3, the
212	index procedure failed to achieve complete LAVA elimination and a post-hoc analysis of CT-channel vs
213	VT-isthmus showed that some of the CT-channels had not been completely transected. During the redo
214	procedure, a VT with a different morphology from the index procedure was successfully mapped and
215	terminated at a site with a mid-diastolic potential corresponding with one of the CT-channels, although using a
216	different exit from the index VT. In the Pt-6, the index procedure ended with a complete LAVA elimination.
217	The post-hoc analysis of CT-channel vs VT-isthmus showed that all regions matched to CT-channels were
218	well ablated As and coordial I AVAs were completely ablated in the index procedure on enjoyrdial approach
	well ablated. As endocardial LAVAs were completely ablated in the index procedure, an epicardial approach

220	those observed during the index procedure, one of which was mappable. The epicardial map demonstrated
221	mid-diastolic potentials at a site immediately opposite to the CT-channel identified on the endocardium and
222	the VT was terminated at this site. Residual epicardial LAVAs identified in this area were all eliminated and
223	no endocardial ablation was required. No recurrence was seen afterward in these two patients.
224	
225	DISCUSSION
226	
227	This study is, to our knowledge, the first to compare the distribution of CT-defined anatomical channels with
228	VT-isthmuses. The main findings are that (1) CT wall thickness maps of the MI scar are feasible and identify
229	CT-channels; (2) These CT-channels are thin, with edges thinner by at least 1 mm; (3) Electrical
230	VT-isthmuses co-localize with one or more of the CT-channels in 100%, and 50% of CT-channels correspond
231	to VT-isthmuses; (4) The CT-channels hosting VT-isthmuses may have some morphological characteristics.
232	CT-channel vs. VT-isthmus
233	In the present study, we found that all VT-isthmuses used one or two CT-channels and that 51.2% of
234	CT-defined channels hosted a VT-isthmus, (Sensitivity of 100% and positive predictive value of 51.2%)
235	(Supplemental table 2).
236	Previous reports have shown that the scar extent on LGE-CMR is significantly associated with
237	VT-inducibility and prognosis in patients with structural heart disease ^{19,20} . In addition, scar transmurality,
238	defined as the ratio of post-infarct scar thickness to left ventricular WT has been associated with EGM

239	characteristics on EAM ^{1-3,21-22} . The utility of both MDCT and CMR in VT ablation has been previously
240	reported ^{7,23} , and MDCT has been shown to reliably identify areas of low voltage, identified using a 3D
241	mapping system ^{7,23} . The present study provides the further possibility that CT-WT channels can be used to
242	identify the VT-isthmus with high sensitivity. In post-MI scar, the thinnest parts (channel edges) are likely to
243	have no or very few surviving bundles. They could therefore act as zones of block, or pseudo-block due to
244	relatively slower transverse conduction, whereas the relatively thicker channels between the thinnest areas
245	may host residual slowly conducting bundles.
246	Although MDCT may identify VT isthmuses, it does not identify whether the channel should be approached
247	from the endocardium versus the epicardium. In Pt-6, all the pre-procedure CT channels appeared to have
248	been ablated using the conventional approach, yet the patient had VT recurrence requiring an epicardial
249	approach. Further, in Pt-7, VT with an epicardial isthmus was observed even though no LAVAs were
250	identified endocardially. Although the endocardial approach is usually sufficient post myocardial infarction,
251	an epicardial approach may be also taken into consideration for re-do procedures where transection of all
252	channels was achieved in the index procedure.
253	CT-channel characteristics more associated with mapped VT-isthmuses
254	As some rapid or unstable VTs were not successfully mapped, we were unable to demonstrate a relationship
255	between the VT-isthmuses and CT-channels in these VTs. Nevertheless, some morphological characteristics

- 256 were statistically associated with mapped VT-isthmuses. Thinner, longer channels, and channels parallel to
- the MA were more frequently functional (associated with a mapped VT-isthmus). However, even long

258	CT-channels are not systematically predictive of VT-isthmuses, particularly in thicker tissue. This observation
259	fits well with another observation in our study, that LAVAs are much less frequent when wall thickness is
260	above 4mm. In these regions, myocardium is healthier, most likely associated with more normal conduction
261	properties, and therefore less likely to participate in a VT-isthmus. These morphological characteristics may
262	be useful to guide ablation of the higher-risk CT-channels. However, more data should be collected; although
263	the channel morphologies were different between those supporting VT and those not, there was significant
264	overlap between groups. Further, the association between VT-isthmuses and channels parallel to the MA
265	further corroboration due to the weak statistical significance and lack of a theoretical explanation for the
266	finding. Although one could speculate that channels bordered by basal scar and the MA support VT more
267	frequently because the MA is a complete anatomical insulator. This is of major importance as we cannot rule
268	out that some CT-channels are functional VT-isthmuses for VTs that were simply not induced in this study. A
269	practical approach (aiming at the best single procedure success rate) could target all CT-channels in order to
270	ensure the most comprehensive ablation of the VT substrate.

271 Relationship between wall thickness and LAVAs

The present study also describes the distribution of LAVAs in the scar area using an high-resolution mapping system. 20-30% of all points in the WT \leq 4 mm had LAVAs. Indeed, LAVAs were overall most frequently

- 274 identified in the thinnest WT area (0-1mm). However, individually, LAVA distribution was highest in this
- thinnest area only in 2 patients, and CT-channels used as VT-isthmus were never found in these thinnest
- 276 regions. These results suggest that LAVA distribution in the thinnest areas (<1mm) may be not associated

277	with the maintenance of VT despite the high prevalence of LAVAs. Although complete LAVA elimination is
278	associated with better outcomes ¹² , LAVA elimination in the thinnest areas may not be always necessary to
279	avoid VT recurrence (at least in slow VT mapped in the present study). Although more detailed characteristics
280	of LAVA such as voltage and/or delay may be associated with the maintenance of VT, LAVA distribution in
281	SR itself may be not enough to narrow the ablation target.
282	Clinical implications
283	CT scans are easy to obtain, reproducible from center to center, and of very consistent quality, allowing for
284	high spatial resolution assessment of the post MI Scar. Wall thickness maps describe CT-channels that host
285	100% of VT-isthmuses. This information - available before the procedure - refines the substrate definition, is
286	highly sensitive and could be more specific than the 3D-EAM of the substrate. By providing more specific
287	and clearly defined ablation targets, this pre-procedural diagnostic phase could help the operator to use a more
288	focused ablation strategy and shorten traditionally long VT ablation procedures.
289	Study limitations
290	The first limitation of the present study is that not all VTs were mappable, and therefore the VTs mapped may
291	not be representative of the whole population of VTs. VTs were not always sufficiently stable or tolerable for
292	complete mapping. However, sufficient mapping data was acquired per patient and CT channel to allow for
293	valid statistical analyses. Another limitation is related to the potential mis-registration between imaging and
294	electroanatomical mapping geometries. This aspect was partly addressed by using state-of-the-art technologies
295	embedded in 3D-EAM, and did not prevent identification of matching CT-channels and VT-isthmuses. 14

296	However, the geographical compatibility between the CT-image and 3D-EAM should be prospectively
297	examined. Third, although the concept is likely to be similar in faster or unstable VTs, this is not proven as the
298	findings are derived from stable slower VTs. Also, the applicability to non-ischemic VTs requires further
299	assessment as the mechanism and distribution of scars (substrates) are different Fourth, especially in patients
300	with ICD storm or incessant VTs, renal dysfunction may prevent contrast CT acquisition and therefore may
301	limit generalizability of these results to sicker patients with VT. Finally, the efficacy and safety should be
302	compared with a standard ablation strategy.
303	
304	CONCLUSION
305	
306	CT scan wall thickness maps identify CT-channels which host VT-isthmuses consistently. Half of the
307	CT-defined channels are associated with the critical isthmus of mapped VT. If not all CT-channels are
308	functional VT-isthmuses, perhaps due to VT non-inducibility, longer and thinner (but>1mm) CT-channels
309	parallel to the mitral annulus are more frequently associated with VT-isthmuses. The integration of these 3D
310	models describing clear and focused targets could help to shorten VT ablation procedures, and potentially
311	improve outcomes, but the clinical impact of this approach needs to be tested in further prospective trials.
312	
313	REFERENCES
314	
315	1. Desjardins B, Crawford T, Good E, et al. Infarct architecture and characteristics on delayed enhanced

magnetic resonance imaging and electroanatomic mapping in patients with postinfarction ventricular
 arrhythmia. Heart Rhythm.2009;6:644–651.

Wijnmaalen AP, van der Geest RJ, van Huls van Taxis CF et al. Head-to-head comparison of
 contrast-enhanced magnetic resonance imaging and electroanatomical voltage mapping to assess
 post-infarct scar characteristics in patients with ventricular tachycardias: real-time image integration and

321 reversed registration. Eur Heart J.2011;32:104–114.

322 3. Dickfeld T,Tian J,Ahmad G,et al. MRI-guided ventricular tachycardia ablation: integration of late

323 gadolinium-enhanced 3D scar in patients with implantable cardioverter-defibrillators. Circ Arrhythm
 324 Electrophysiol.2011;4:172–84.

325 4. Mesubi O, Ahmad G, Jeudy J, et al. Impact of ICD artifact burden on late gadolinium enhancement

326 cardiac MR imaging in patients undergoing ventricular tachycardia ablation. Pacing Clin Electrophysiol.

327 2014;37:1274–83.

- Gerber BL, Belge B, Legros GJ, et al. Characterization of acute and chronic myocardial infarcts by
 multidetector computed tomography: comparison with contrast-enhanced magnetic resonance. Circulation.
 2006;113:823–833.
- Kanza RE,Higashino H,Kido T, et al. Quantitative assessment of regional left ventricular wall thinning
 and thickening using 16 multidetector row computed tomography: comparison with cine magnetic
 resonance imaging. Radiat Med.2007;25:119–126.
- Tian J,Jeudy J,Smith MF,et al. Three-dimensional contrast-enhanced multidetector CT for anatomic,
 dynamic, and perfusion characterization of abnormal myocardium to guide ventricular tachycardia
 ablations. Circ Arrhythm Electrophysiol.2010;3:496–504.
- 8. Komatsu Y, Cochet H, Jadidi A, et al. Regional myocardial wall thinning at multidetector computed
 tomography correlates to arrhythmogenic substrate in postinfarction ventricular tachycardia: Assessment

- of structural and electrical substrate. Circ Arrhythm Electrophysiol. 2013;6:342-350.
- 340 9. Cochet H, Komatsu Y, Sacher F, et al. Integration of merged delayed-enhanced magnetic resonance
- 341 imaging and multidetector computed tomography for the guidance of ventricular tachycardia ablation: A
- 342 pilot study. J Cardiovasc Electrophysiol. 2013;24:419-426.
- 343 10. Yamashita S,Sacher F,Mahida S,et al. The role of high-resolution image integration to visualize left
- 344 phrenic nerve and coronary arteries during epicardal ventricular tachycardia ablation. Circ Arrhythm
- 345 Electrophysiol. 2015;8:371-380.
- 346 11. Stolzmann P, Scheffel H, Leschka S, et al. Reference values for quantitative left ventricular and left atrial
 347 measurements in cardiac computed tomography. Eur Radiol. 2008;18:1625–1634.
- 348 12. Sosa E, Scanavacca M, d'Avila A, Pilleggi F. A new technique to perform epicardial mapping in the
 349 electrophysiology laboratory. J Cardiovasc Electrophysiol.1996;7:531–536.
- Jaïs P, Maury P, Khairy P, et al. Elimination of local abnormal ventricular activities: a new end point for
 substrate modification in patients with scar-related ventricular tachycardia. Circulation. 2012;125:2184–
 2196.
- 14. Takigawa M, Derval N, Frontera A, et al. Revisiting anatomic macroreentrant tachycardia after atrial
 fibrillation ablation using ultrahigh-resolution mapping: Implications for ablation. Heart
 Rhythm.2018;15:326-333
- Takigawa M, Derval N, Martin CA, et al. A simple mechanism underlying the behavior of reentrant atrial
 tachycardia during ablation. Heart Rhythm. 2019;16:553-561.
- 358 16. Sacher F, Duchateau J, Capellino S, et al. Voltage threshold for high density mapping catheter with short
 359 interspaced small electrodes. Heart Rhythm 2016;13:S32. AB014–02.
- 360 17. Martin CA, Takigawa M, Martin R, et al. Use of Novel Electrogram "Lumipoint" Algorithm to Detect
 361 Critical Isthmus and Abnormal Potentials for Ablation in Ventricular Tachycardia. JACC Clin
 362 Electrophysiol.2019;5:470-479.
- 363 18. Stevenson WG, Friedman PL, Sager PT, et al. Exploring postinfarction reentrant ventricular tachycardia

- 364 with entrainment mapping. J Am Coll Cardiol.1997;29:1180-1189.
- Roes SD,Borleffs CJ,van der Geest RJ,et al. Infarct tissue heterogeneity assessed with contrast-enhanced
 MRI predicts spontaneous ventricular arrhythmia in patients with ischemic cardiomyopathy and
 implantable cardioverter-defibrillator. Circ Cardiovasc Imaging. 2009;2:183–190.
- 368 20. Nazarian S,Bluemke DA,Lardo AC, et al. Magnetic resonance assessment of the substrate for inducible
 369 ventricular tachycardia in nonischemic cardiomyopathy. Circulation. 2005;112:2821–2825.
- 370 21. Perin EC, Silva GV, Sarmento-Leite R, et al. Assessing myocardial viability and infarct transmurality with
- left ventricular electromechanical mapping in patients with stable coronary artery disease: validation by
 delayed-enhancement magnetic resonance imaging. Circulation. 2002;106:957–961.
- 373 22. Codreanu A,Odille F,Aliot E, et al. Electroanatomic characterization of post-infarct scars comparison with
- 374 3-dimensional myocardial scar reconstruction based on magnetic resonance imaging. J Am Coll Cardiol.
 375 2008;52:839–842.
- 23. Esposito A,Palmisano A,Antunes S,et al. Cardiac CT With Delayed Enhancement in the Characterization
 of Ventricular Tachycardia Structural Substrate: Relationship Between CT-Segmented Scar and
 Electro-Anatomic Mapping. JACC Cardiovasc Imaging.2016;9:822-832.

Pt No	Age	Gender	Scar location	EF	Procedure No	HT	DM	DL	smoking	ICD	beta-blocker	Amiodarone
1	59	М	Inferior, lateral	25	3	У	n	У	У	у	у	у
2	29	Μ	Anterior, lateral	28	3	n	n	n	n	У	у	n
3	62	Μ	Anterior, septal	30	1	У	n	У	cessation	У	У	У
4	75	Μ	Inferior, septal	40	4	У	n	У	У	У	У	У
5	47	F	Anterior, septal	31	1	n	n	n	У	у	У	n
6	48	М	Anterior, septal	30	2	n	n	У	У	у	У	У
7	71	М	Inferior, lateral	40	4	У	у	У	cessation	У	У	У
8	68	Μ	Inferior, septal	45	1	У	n	У	У	у	У	n
9	72	F	Inferior	36	1	n	n	У	У	у	У	У

380 DL,Dyslipidemia; DM,diabetes mellitus; EF,ejection fraction; F,female; HT,hypertension; ICD,implantable cardioverter defibrillator; M,male

Dt No	Total scar area,	Dense scar area	Number of	Longth mm	W7: dth man	A	WT (channel center)	WT (channel edge)	Channel parallel
Pt No.	cm^2	,cm ²	CT-channel	Length, mm	Width, mm	Area, cm ²	,mm	,mm	to the MA
1	121.81	44.71	4	37.8[24.0-58.4)	11.9[10.0-17.5]	1.93[1.63-4.43]	2.4[2.2-3.4]	1.9[1.5-2.3]	3[75.0%]
2	118.92	13.26	7	20.7[17.6-26.1]	7.9[7.3-11.5]	1.03[0.88-1.74]	3.5[2.3-3.7]	2.9[2.1-3.1]	4[57.1%]
3	110.1	60.8	7	38.8[31.4-62.0]	14.0[9.2-32.0]	1.46[1.23-12.0]	2.3[1.9-3.5]	1.3[0.9-1.7]	4[57.1%]
4	46.4	20.2	3	17.7[9.9-36.8]	8.6[7.9-9.0]	1.59[0.90-1.92]	2.1[1.0-2.5]	0.8[0.6-0.9]	2[66.7%]
5	47.7	17.1	4	15.0[11.0-21.7]	5.1[3.4-9.8]	0.90[0.54-1.34]	2.3[2.0-2.7]	1.4[0.7-1.6]	4[100%]
6	85.1	24.8	7	33.2[30.0-44.9]	16.5[10.9-19.9]	1.75[1.55-3.58]	3.0[2.1-4.6]	1.3[0.9-1.7]	2[28.6%]
7	86.4	51.9	1	52.5	18.1	3.79	2.1[2.1-2.1]	0.7[0.7-0.7]	1[100%]
8	45	8	5	18.7[15.6-22.6]	7.2[6.4-16.8]	1.29[1.11-1.75]	2.8[2.3-3.5]	2.0[1.9-2.4]	3[60.0%]
9	54.9	36.3	3	36.8[33.2-41.1]	7.7[7.0-44.6]	1.76[1.11-2.78]	1.7[1.2-2.1]	0.6[0.6-0.9]	2[66.7%]
dian	85.1[47.1-114.5]	24.8[15.2-48.3]	4[3-7]	30.0[18.5-40.2]	10.9[7.2-15.9]	1.55[1.05-2.28]	2.4[2.1-3.5]	1.6[0.9-2.2]	24/41[58.5%]

382 Table 2. CT-channel

383

384 CT, computed tomography; MA, mitral annulus; WT, wall thickness

Table 3. VT and acute ablation result

387

Pt No.	No of induced VT	No of mapped VT	Morphology	VTCL, ms	mapped VT, Points number	loop	Isthmus parallel to the MV	VT termination	Endpoint (LAVA elimination)	Post RF inducibility
1	4	1	RBBB	508	10546	dual	Y	Y	Complete	Ν
2	7	1	RBBB	275	5875	dual	Y	Y*	Complete	Ν
3	6	2 (VT1)	RBBB	393	5233	single	Ν	Y*	Partial	Rapid VT (200bpm)
		(VT2)	RBBB	446	12397	dual	Ν	Y		
4	1	1	RBBB	458	8368	single	Y	Y	Complete	Ν
5	2	1	LBBB	379	890	dual	Y	Ν	Complete	Ν
6	2	1	LBBB	521	4040	dual	Ν	Y	Complete	Ν
7	1	1	LBBB	410 (epi)	53085	dual	Y	Y	Complete	Ν
8	5	1	RBBB	426	9151	dual	Y	Y*	Complete	Ν
9	4	1	RBBB	492	6530	single	Y	Y	Complete	Not tested

388

389 CL,cycle length; LAVA,local abnormal ventricular activity; LBBB,left bundle branch block; RF,radiofrequency; RBBB,right bundle blanch block; VT,ventricular

390 tachycardia

391 *Mechanical termination on the VT-isthmus

393 Table 4. CT-channel characteristics associated with VT-isthmuses

394

CT-channel characteristics	Not hosting diastolic activity	Hosting diastolic activity	Univariate	Multivariate	OR (95% CI)
	during VT (N=20)	during VT (N=21)	P-value	P-value	
Length, mm	21.2[17.3-36.8]	33.2[25.7-43.0]	0.036	0.04	1.05(1.00-1.10)
Width, mm	9.0[6.7-16.5]	11.5[7.8-15.5]	0.35		
Area, cm ²	1.49[1.00-1.75]	1.69[1.17-2.55]	0.3		
Parallel to the MA, n [%]	8[40.0%]	16[76.2%]	0.027	0.07	3.93(0.89-17.42)
Isthmus central thickness, mm	2.7[2.3-3.7]	2.2[1.9-2.9]	0.042	0.03	0.36(0.14-0.90)
Isthmus edge thickness, mm	1.9[0.9-2.6]	1.4[0.9-1.7]	0.21		
Distribution of the LAVA on the channel, %	13.2[5.7-42.2]	38.6[14.8-57.4]	0.09		

395 LAVA,local abnormal ventricular activity; MA,mitral annulus

396

397 Figure legends

398 Figure 1: Registration of CT image on the 3D mapping system.

399 Activation map acquired from the Rhythmia mapping system is merged on the geometry with the MDCT model off-line. Identifiable anatomic reference points

400 (superior and inferior vena cava, left atrium, coronary sinus, aortic root, left ventricular apex, and mitral annulus [3, 6, 9, and 12 o'clock]) were used as landmarks.

401

402 Figure 2: CT-defined wall-thickness channels

403 CT-channels are defined according to the 3 criteria; (1) Abnormal thickness (<5 mm) (2) Thickness on both edges thinner by at least 0.5mm than inside the channel 404 (3)Length superior to width. Channel edges are described as white dots lines, and each channel is defined as white arrows.

405

406 Figure 3. CT-channels vs. VT-activation map

407 VT activation map was merged on the WT-map in (A) and (B). Example (A) shows clinical monomorphic VT in 59yo man with inferolateral infarction. One

408 CT-channel covered diastolic activation as shown in three EGMs, where WT of the CT-channel is 2-4mm, and the edge is <2mm and mitral annulus. VT was

409 terminated during ablation in this location, and the same VT was not induced after ablation at this site. Example (B) shows recurrent monomorphic VT in 71yo man

410 with inferolateral infarction. Complete LAVA elimination with non-inducibility was achieved endocardially at the previous session. CT-channel corresponded with

411 epicardial VT-isthmus where the central WT is 2-4mm bordered between the dense scar<2mm and mitral annulus. Epicardial EGMs on the isthmus are shown in the

412 figure.

413 CT, computed tomography; EGM, electrograms; LAVA, local abnormal ventricular activity; WT, wall thickness; VT, ventricular tachycardia

Figure 1.

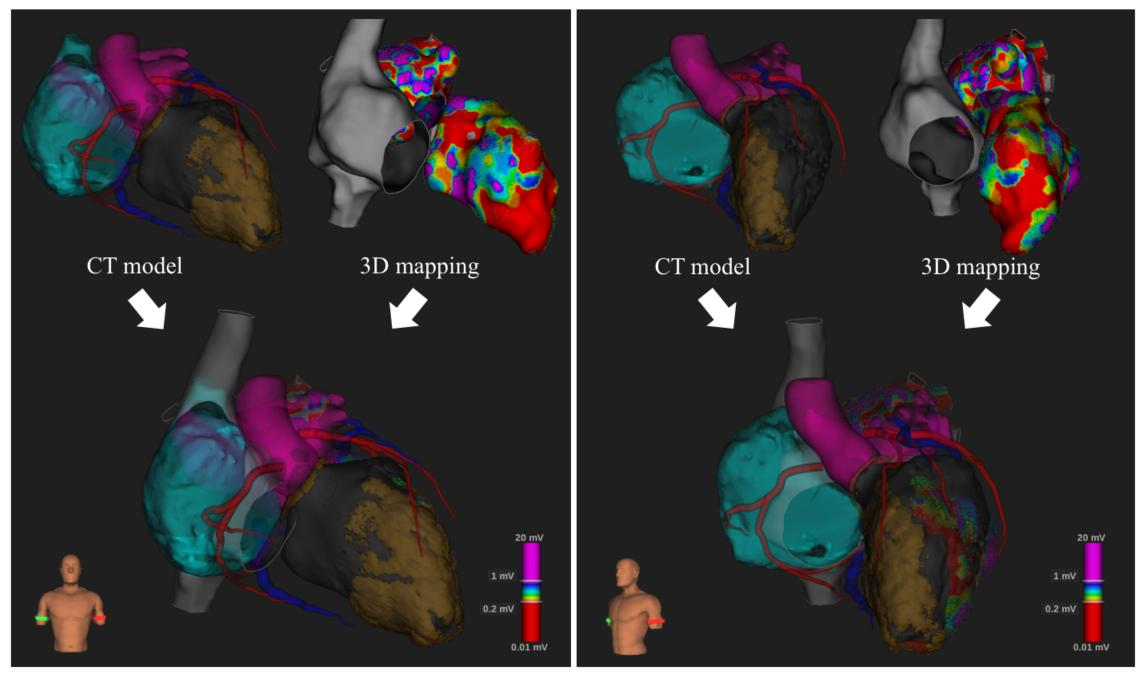

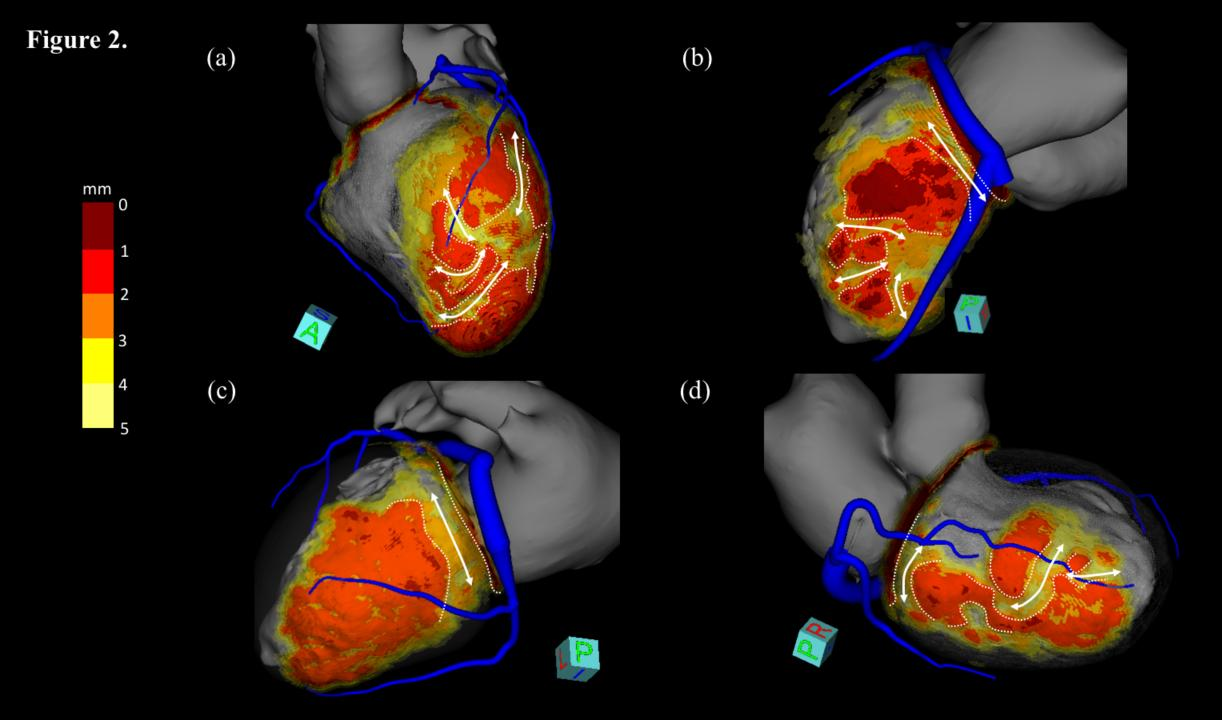

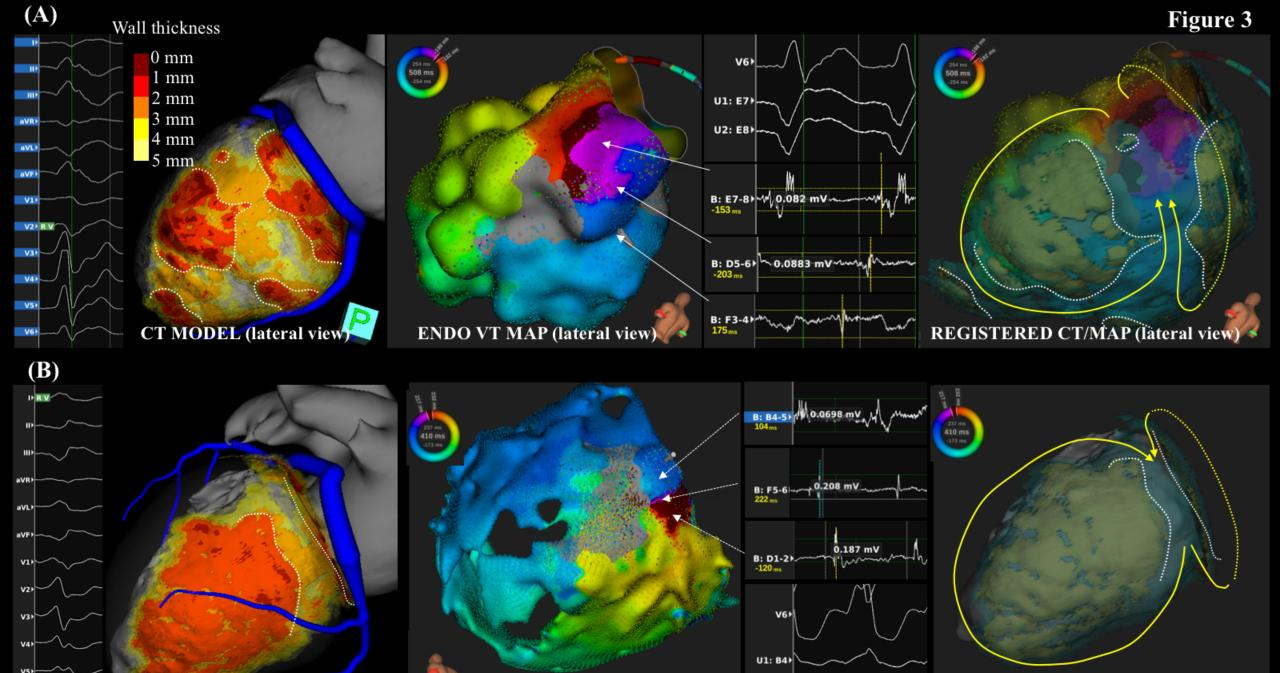

U2: B5

CT MODEL (lateral view)

P

PI VT MAP (latetal view)

REGISTERED CT/MAP (latetal view)