

Improved cerebral microbleeds detection using their magnetic signature on T2*-phase-contrast: a comparison study in a clinical setting

Takoua Kaaouana, Anne Bertrand, Fatma Ouamer, Bruno Law-Ye, Nadya Pyatigorskaya, Ali Bouyahia, Nathalie Thiery, Carole Dufouil, Christine Delmaire, Didier Dormont, et al.

▶ To cite this version:

Takoua Kaaouana, Anne Bertrand, Fatma Ouamer, Bruno Law-Ye, Nadya Pyatigorskaya, et al.. Improved cerebral microbleeds detection using their magnetic signature on T2*-phase-contrast: a comparison study in a clinical setting. Neuroimage-Clinical, 2016, 10.1016/j.nicl.2016.08.005. hal-01406920

HAL Id: hal-01406920 https://inria.hal.science/hal-01406920

Submitted on 1 Dec 2016

HAL is a multi-disciplinary open access archive for the deposit and dissemination of scientific research documents, whether they are published or not. The documents may come from teaching and research institutions in France or abroad, or from public or private research centers. L'archive ouverte pluridisciplinaire **HAL**, est destinée au dépôt et à la diffusion de documents scientifiques de niveau recherche, publiés ou non, émanant des établissements d'enseignement et de recherche français ou étrangers, des laboratoires publics ou privés.

Accepted Manuscript

Improved cerebral microbleeds detection using their magnetic signature on T2*-phase-contrast: a comparison study in a clinical setting

Takoua Kaaouana, Anne Bertrand, Fatma Ouamer, Bruno Law-ye, Nadya Pyatigorskaya, Ali Bouyahia, Nathalie Thiery, Carole Dufouil, Christine Delmaire, Didier Dormont, Ludovic de Rochefort, Marie Chupin



PII:	S2213-1582(16)30141-3
DOI:	doi: 10.1016/j.nicl.2016.08.005
Reference:	YNICL 786

To appear in: NeuroImage: Clinical

Received date:27 April 2016Revised date:31 July 2016Accepted date:3 August 2016

Please cite this article as: Kaaouana, Takoua, Bertrand, Anne, Ouamer, Fatma, Lawye, Bruno, Pyatigorskaya, Nadya, Bouyahia, Ali, Thiery, Nathalie, Dufouil, Carole, Delmaire, Christine, Dormont, Didier, de Rochefort, Ludovic, Chupin, Marie, Improved cerebral microbleeds detection using their magnetic signature on T2*-phasecontrast: a comparison study in a clinical setting, *NeuroImage: Clinical* (2016), doi: 10.1016/j.nicl.2016.08.005

This is a PDF file of an unedited manuscript that has been accepted for publication. As a service to our customers we are providing this early version of the manuscript. The manuscript will undergo copyediting, typesetting, and review of the resulting proof before it is published in its final form. Please note that during the production process errors may be discovered which could affect the content, and all legal disclaimers that apply to the journal pertain.

Improved cerebral microbleeds detection using their magnetic signature on T2*-phase-contrast: a comparison study in a clinical setting

Authors

Takoua Kaaouana^{1,2,3,4,5,6}, Anne Bertrand^{1,2,3,4,5,7}, Fatma Ouamer⁷, Bruno Law-ye^{1,7}, Nadya Pyatigorskaya^{1,7}, Ali Bouyahia^{1,2,3,4,5,6}, Nathalie Thiery⁸, Carole Dufouil^{8,9}, Christine Delmaire¹⁰, Didier Dormont^{1,2,3,4,5,7}, Ludovic de Rochefort¹¹ and Marie Chupin^{1,2,3,4,5}

Institutions:

- 1. Sorbonne Univ, UPMC Univ Paris 06, UM 75, ICM, F-75013 Paris, France
- 2. Inserm, U1127, ICM, F-75013 Paris, France
- 3. CNRS, UMR 7225, ICM, F-75013 Paris, France
- 4. ICM, Paris, France
- 5. Inria, Aramis project-team, Centre Paris-Rocquencourt, France
- 6. CATI, Paris, France,
- 7. Neuroradiology, CHRU Pitié Salpêtrière, Paris, France
- 8. CIC-EC7, CHU de Bordeaux, Pole de Sante Publique, Bordeaux, France
- 9. Univ. Bordeaux, ISPED, Centre INSERM U897-Epidemiologie-Biostatistique & CIC-EC7, Bordeaux, France
- 10. Neuroradiology, CHRU Roger Salengro, Lille, France,
- 11. Univ. Paris-Saclay, CNRS IR4M UMR8081, Orsay, France,

Corresponding author: Takoua KAAOUANA

- E-Mail : kaaouana.takoua@gmail.com
- Tel : +33 1 57 27 40 18 Fax : +33 1 57 27 47 94
- Address:

Centre de Recherche de l'Institut du Cerveau et de la Moelle Epinière

UMR 7225 CNRS - UMRS 975 INSERM

Hôpital de la Salpêtrière

47, Bd de l'Hôpital 75013 PARIS Cedex

Abstract

Introduction/Purpose: In vivo detection of cerebral microbleeds (CMBs) from T2* gradient recalled echo (GRE) magnitude image suffers from low specificity, modest inter-rater reproducibility and is biased by its sensitivity to acquisition parameters. New methods were proposed for improving this identification, but they mostly rely on 3D acquisitions, not always feasible in clinical practice. A fast 2D phase processing technique for computing internal field maps (IFM) has been shown to make it possible to characterize CMBs through their magnetic signature in routine clinical setting, based on 2D multi-slice acquisitions. However, its clinical interest for CMBs identification with respect to more common images remained to be assessed. To do so, systematic experiments were undertaken to compare the ratings obtained by trained observers with several image types, T2* magnitude, Susceptibility Weighted Imaging reconstructions (SWI) and IFM built from the same T2*-weighted acquisition.

Materials/Methods: 15 participants from the MEMENTO multi-center cohort were selected: six subjects with numerous CMBs (20+/-6 CMBs), five subjects with a few CMBs (2 +/-1 CMBs) and four subjects without CMB. 2D multi-slice T2* GRE sequences were acquired on Philips and Siemens 3T systems. After pilot experiments, T2* magnitude, Susceptibility Weighted Imaging (SWI) minimum intensity projection (mIP) on three slices and IFM were considered for the rating experiments. A graphical user interface (GUI) was designed in order to consistently display images in random order. Six raters of various background and expertise independently selected "definite" or "possible" CMBs. Rating results were compared with respect to a specific consensus reference, on both lesion and subject type points of view.

Results: IFM yielded increased sensitivity and decreased false positives rate (FPR) for CMBs identification compared to T2* magnitude and SWI-mIP images. Inter-rater variability was decreased with IFM when identifying subjects with numerous lesions, with only a limited increase in rating time. IFM thus appears as an interesting candidate to improve CMBs identification in clinical setting.

Keywords: Microbleeds, Magnetic susceptibility, Phase MRI, SWI

Introduction

Cerebral microbleeds (CMBs), described as small foci of chronic blood products within brain parenchyma (Greenberg et al. 2009), were first seen in patients with small vessel diseases on specific MRI sequences that are sensitive to magnetic susceptibility. Correlation of these radiological findings with histopathological studies has generated considerable interest (Cordonnier 2011). CMBs are now commonly reported in the general population as well as in patients with specific disorders (Conijn et al. 2011). CMBs' prevalence is highly variable among reports: from 47% to 80% in patients with intra-cerebral hemorrhage (Lee et al. 2004; Naka et al. 2004), from 8% to 71% in patients with ischemic stroke (Naka et al. 2004; Tsushima, Aoki, and Endo 2003), from 17% to 46% in patients with cognitive decline and dementia (C. Cordonnier et al. 2006; Hilal et al. 2014) and about 20% in healthy elderly population (Cordonnier 2011). Deep brain CMBs are associated with hypertensive arteriopathy (HTA), while those close to the cortex are associated with cerebral amyloid angiopathy (CAA), although they may also be present in patients with isolated cerebral small vessel disease (Park et al. 2013).

CMBs identification using MRI remains complicated (Cordonnier 2011; Greenberg et al. 2009). As made of hemosiderin, they can be described as strongly super paramagnetic iron–storage complexes (Cordonnier 2011), whereas the surrounding brain parenchyma is diamagnetic. Thus, this magnetic susceptibility difference with surrounding brain parenchyma makes CMBs appear as magnetic inclusions, causing a local magnetic field inhomogeneity similar to the one that would be created by a unit dipole. At the voxel level, this inhomogeneity leads to intra-voxel phase dispersion and strong T2*-contrast. CMBs' detection is thus commonly based on Gradient Recalled Echo (GRE) T2*-weighted magnitude images, in which they appear as areas of signal loss. However, their appearance on these sequences is sensitive to imaging parameters such as echo time (TE) and B 0 field strength. Furthermore, blood vessels and cerebral micro-calcifications (CMCs) also have strong T2* effects and can be misidentified as CMBs. Physiologic calcifications commonly found in specific areas (e.g. pineal gland, choroid plexus, basal ganglia) can easily be identified but smaller calcifications at unexpected localization sometimes require a CT scan (Yamada et al. 1996).

Specific GRE-based solutions have been proposed to address these issues or related ones, including different acquisition protocols and/or different signal processing methods such as Susceptibility weighted imaging (SWI) (Cheng et al. 2013; Goos et al. 2011; Nandigam et al. 2009; Vernooij et al. 2008), Enhanced Susceptibility weighted angiography (ESWAN) (Guo et al. 2013), Quantitative susceptibility mapping (QSM) (Klohs et al. 2011; Liu et al. 2012; McAuley et al. 2010), internal field maps (IFM) (Guo et al. 2013; Kaaouana et al. 2015). SWI has already been considered for the diagnosis of CMBs. It is based on combining phase and magnitude images from 3D high resolution GRE acquisitions and aims at increasing detection sensitivity for paramagnetic structures such as veins

or hemorrhages (Goos et al. 2011; E. M Haacke et al. 2009; E. Mark Haacke and Reichenbach 2011; Nandigam et al. 2009; Reichenbach et al. 1997). A comparison between SWI and GRE T2* reported that conventional GRE T2* magnitude missed 67% of CMBs compared to SWI (Nandigam et al. 2009; Cheng et al. 2013; Vernooij et al. 2008). The QSM reconstruction technique, aiming at quantifying susceptibility, should make it possible to estimate the real lesion load. A validation study on 3D multi-echo GRE T2* acquisitions on ten patients suspected of having experienced a stroke reported that the total susceptibility (TS) of CMBs was more consistent than CMBs size measurement (Liu et al. 2012). Nevertheless, SWI, ESWAN and QSM techniques have been designed and evaluated with 3D multi-echo GRE T2* acquisitions which may not be available in large cohorts. Internal field maps (IFM) can be computed with standard parameters from phase images of routine 2D T2* GRE single echo acquisitions. A method based on 2D harmonic filtering (2DHF) (Kaaouana et al. 2015) has been shown to allow generating appropriate internal field maps for discriminating CMBs and visualizing the dipole field patterns created by CMBs; this magnetic signature could be used in CMBs' characterization.

Overall, CMBs' detection has limited reproducibility and is observer dependent (de Bresser et al. 2013; Charidimou, Shakeshaft, and Werring 2012). This can be explained by confounding structures and artifacts as well differences in acquisition settings between studies. Previous studies comparing rating performance for advanced images vs standard magnitude images did in fact combine the advantages of 3D acquisitions with those of the new pre-processing techniques. Here, we aimed at evaluating the specific advantages of advanced image processing technique for CMB's identification by trained raters. In fact, 3D GRE T2*-weighted acquisitions may not always be feasible in clinical setting and 2D acquisitions make it possible to ensure uniformity in multi-center clinical studies while guaranteeing reasonable acquisition time. Thus, routine 2D multi-slice GRE acquisitions were used as inputs in this study from which several types of reconstructions were derived: magnitude images, SWI-like images, and preprocessed phase images (IFM).

The paper is organized as follows. In the first part, the dataset used for this comparison study is presented, followed by a description of the advanced pre-processing techniques and comparison experiments. Results are then detailed in the second part, regarding the reliability of the reference built specifically for this study and the performance of the method on both "single lesion" and "subject" points of view.

Material and Methods

Evaluation dataset

The evaluation dataset was extracted from data acquired for the ongoing French national cohort named MEMENTO (Chene et al. 2014). MRI and PET acquisitions, provided by a network of 24 centers with

MRI systems from different manufacturers, models and field strengths, are monitored by the CATI, the French National Platform for Multi-center Neuroimaging Studies (http://www.cati-neuroimaging.com/). A sub-sample of the first 382 MEMENTO participants were evaluated for CMBs (Kaaouana et al. 2015), and 77 subjects with CMBs were identified. This prevalence of 20% for this population (mean age was 55) was consistent with the prevalence reported for elderly subjects (Cordonnier 2011). For the current evaluation study, 15 subjects were selected in order to analyze six subjects with numerous CMBs [13-30 CMB], five subjects with few CMBs [1-4 CMB] and four subjects without CMB. MRI data for these 15 subjects were acquired on either Siemens (four centers, Verio systems, seven subjects) or Philips (three centers, Achieva systems, eight subjects) 3T systems. The acquisition protocol was described in (Kaaouana et al. 2015).

Methods

CMBs are made of hemosiderin and are detected on GRE images because of the local magnetic susceptibility variation they yield. Besides, GRE phase images are proportional to magnetic field variations and thus sensitive to local susceptibility variations. Both magnitude and phase images will thus be considered in this study.

However, phase image analysis for local field variations is not straightforward. In fact, phase wraps appear on the images because phase is defined in the $[-\pi, \pi]$ interval and local variations are hidden in large scale field variations resulting from background effects, dominated by the magnetic susceptibility sharp edge of air-tissue interfaces.

The extraction of relevant internal field information thus requires two preliminary steps: phase unwrapping and background field removal (E. Mark Haacke and Reichenbach 2011). These two preprocessing steps are embedded in the two methods chosen for this study, SWI and IFM, as described below.

Susceptibility Weighted Imaging (SWI)

SWI relies on combining phase and magnitude images (E. Mark Haacke and Reichenbach 2011), phase information being used to enhance blood-related contrast on magnitude image (e.g. veins). Phase images are first high-pass filtered (HPF) to extract local information and then transformed in a phase mask with values in the [0; 1] interval. In this study, the HPF phase image was obtained through the following steps. The complex-valued image was first generated from magnitude and phase images. It was then low-pass filtered slice by slice with a two dimensional Gaussian filter in Fourier domain. The HPF phase image was then estimated as the phase component of the ratio between complex-valued and low-pass-filtered images. The HPF phase image was then transformed in a consistent phase mask which was then applied N times on the original magnitude image to highlight voxels with a high

phase value. The standard-deviation of the Gaussian filter, σ , and the N parameter were empirically chosen in order to optimize the setting for CMBs detection on 2D data. The σ parameter was set to 36 pixels, as recommended in (E. Mark Haacke and Reichenbach 2011), and N was set to 8.

Internal Field Map (IFM)

A 2D-based method for phase unwrapping and harmonic filtering, based on solving Poisson equation (Song et al. 1995), has been proposed as an efficient mean for obtaining the IFM (Kaaouana et al. 2015) on 2D acquisitions. This method was shown to solve the potential slice-to-slice phase inconsistency that may occur in 2D multi-slice T2* GRE datasets. The magnetic field observed inside the brain, *B*, can be decomposed as the sum of the magnetic field due to internal sources, B_{in} , and the one induced by external sources, B_{out} . From Maxwell's equations, B out is harmonic inside the brain $(\Delta B_{out}=0)$, resulting in $\Delta B=\Delta B_{in}$ (Δ denotes the Laplacian). Consequently, field variations due to external sources can be filtered out through a second order derivative, followed by a second order integration using adequate boundary conditions. In the process, the Laplacian of the field B_{in} , which locally depends on susceptibility distribution, is set to 0 outside the brain to remove external susceptibility effects. Paramagnetic dot-like inclusions such as CMBs appear as a dipolar field on the resulting IFM (see Figure <u>1</u> and (Kaaouana et al. 2015)). CMBs can be better discriminated by this magnetic signature.

Figure 1 here

Figure 1: Magnitude image (a) raw phase image (b), IFM (c), SWI (d), SWI-mIP, minimum intensity projection on three consecutive slices (e) are displayed.

Evaluation experiments

In order to determine the influence of the type of image for CMBs' identification, rating was performed by several raters in different conditions. A pilot experiment was first carried-out in order to determine the optimal settings for the rating experiments (see appendix 1 for more details). Three types of images were finally considered as good candidates for CMBs rating in clinical setting: T2* magnitude image, SWI-mIP image (mIP being done on three slices with a resulting slab thickness of 7.5 mm) and IFM image.

Experiment

Rating was performed independently by six raters (one session each) with various levels of expertise: a trained clinical research assistant, a trained engineer, two junior neuroradiologists and two senior neuroradiologists. For each rater, all scans were scored in a single session. All observers were blind to image type, clinical information and other ratings. In order to facilitate detection, interactive

visualization tuning was embedded in a specific Graphical User Interface (GUI) built with GUIDE in MATLAB (see Figure <u>6</u> appendix 1). As in MARS (S. M. Gregoire et al. 2009) and BOMBS (Charlotte Cordonnier et al. 2009) rating scales, a certainty score was included and CMBs could be categorized as "definite" or "possible". The aim of this categorization was both to facilitate the rating in case of uncertainty and to differentiate the amount of variability that came from clear and dubious CMBs. CMBs were defined as small round areas of signal loss on axial slices without 3D connectivity that would characterize vessels on sequences that are sensitive to magnetic susceptibility. Their size may vary from 2 to 10 mm (Greenberg et al. 2009).

Building-up of the reference

After the series of ratings was completed, a reference was built by two trained neuroradiologists, one of whom did not participate to the comparison experiments. All the CMBs that were detected by any rater on any image during comparison experiments were reassessed independently by each trained neuroradiologist. Here, the three image types were displayed simultaneously through a specific GUI (reference GUI). The resulting two sets of 15 reference images were then combined to create a set of 15 consensus images using a given explicit scoring rule (Table <u>1</u>). Briefly, if a lesion was identified by both observers and at least one observer considers it as definite, then it was rated as "definite CMB" in the consensus. If it was identified by only one observer as "possible" then it was discarded from the reference. If it was identified by only one observer as "definite", then it was considered as a "possible CMB".

			E	xp.1	
			no	р	d
		no	no	no	р
\bigcirc	Exp.2	р	no	р	d
		d	р	d	d

Table 1: Reference consensus building up, scoring rules: "no" for discarded lesion, "p" for "possible CMB" and "d" for "definite CMB".

Because of the well-known inter-rater variability when rating CMBs, the reliability of the consensus reference needed to be evaluated, to ensure that the consensus rating could be considered as a meaningful reference. Rating experiments were then analyzed on a lesion-based point of view by comparing the decision of each rater for each lesion in the reference. Two types of identification were analyzed: 1. all detected CMBs (either definite or possible); 2. CMBs detected as definite only. Furthermore, in order to assess clinical usefulness, ratings and reproducibility analyses were carried out on a subject-type point of view, by classifying patients in three groups: no CMB (G1), few CMBs (G2, less than 10 CMBs) and numerous CMBs (G3, more than 10 CMBs). Finally, rating durations

were also analyzed, in order to evaluate clinical feasibility of IFM-based rating with respect to more standard T2* magnitude and SWI-mIP.

Results

The specificity (defined as TN/(TN + FP)) cannot be determined since TN (true negatives) is not a meaningful measure in CMBs detection. Here, the performance of each rater is characterized through the false positives (FP) rate (FPR), false negatives (FN) and true positives (TP). Dice coefficients $\left(\frac{2TP}{2TP+FN+FP}\right)$, which combines TP, FP and FN, were also calculated for each rater.

Reference

In order to evaluate the reliability of the consensus reference, detected CMBs were compared between expert raters. Results are given in Table <u>2</u>, through the number of CMBs (all or definite CMBs) detected by each of the two expert raters, the number of CMBs detected by both raters (overlap) or by a single rater (discrepancy) and the number of CMBs on the consensus computed by the scoring rules described in Table <u>1</u>.

	expe	ert.1	expe	ert.2	Overla	ap / discre	epancy	conse	ensus
subject	d	all	d	all	d/d	d/p	d/no	d	all
2	0	2	0	0	0	0	0	0	0
12	0	1	0	0	0	0	0	0	0
13	0	1	0	0	0	0	0	0	0
15	0	4	0	0	0	0	0	0	0
6	0	0	1	1	0	0	1	0	1
5	0	2	1	1	0	1	0	1	1
10	2	5	2	2	2	0	0	2	2
1	4	7	1	2	1	1	2	2	4
8	3	6	4	4	3	1	0	4	4
9	12	12	12	16	11	0	2	11	13
11	15	15	15	15	14	0	2	14	16
7	16	17	12	16	11	3	3	14	17
3	17	18	15	17	9	1	13	10	23
4	19	24	16	24	12	6	5	18	24
14	30	30	12	36	12	18	0	30	30
Total	118	144	91	134	75	31	28	106	135

Table 2: Reference building-up: CMBs detected by expert raters and consensus result. "d" refers to "definite" CMBs and "all" to the sum of definite and possible CMBs. "d/d" is the number of CMBs detected as definite by both raters. "d/p" is the number of CMBs detected as definite by one rater and

possible by the other, "d/no" is the number of CMBs detected as "definite" by one observer while not detected by the other.

Cohen's kappa coefficient was computed to compare between raters the number of CMBs detected for each subject. When considering all lesions, the kappa value was 0.5 (p-value=0.01) and for definite lesions only, the kappa value was 0.54 (p-value=0.02).

Overall, the agreement on CMBs detection was satisfactory. Apart from one subject (subject 3 with 13 discrepant CMBs), the discrepancy between both raters was negligible (median for "no CMB": 0, "few CMBs": 0 and "numerous CMBs": 2.5). Examples of between-raters discrepancies are illustrated in Figure <u>2</u>.

Figure 2 here

Figure 2: between-raters discrepancies during reference building-up; First column: magnitude images, second column: SWI-mIP images, third column: internal field map. First two rows: discrepancy cases from subject 3. Lesions shown here by red and green arrows are doubtful due to their shape that can be seen either as two adjacent round CMBs or as a relatively linear structure like a blood vessel. The CMB showed by the yellow arrow is very close to susceptibility artifact. Last two rows: discrepancy cases from subject 14. CMBs pointed by orange and blue arrows may have been ambiguous because of low contrast.

Rating results: lesion-based point of view

Blind ratings were analyzed with respect to the consensus reference, in order to evaluate the performance of each image type independently for lesion detection. Because of the large variability in lesion number between subjects, TP, FP and FN were computed for each rater over all the CMBs detected on all subjects. Note that "all" refers to the union of "definite" and "possible" CMBs. The overall count of CMBs detected by each rater is given in Table <u>3</u> for the three image types (T2* magnitude, SWI-mIP and IFM). Total numbers of CMBs, TP, FN and FP are detailed for each rater.

IFM yields a slight improvement of the overall ratings with respect to T2* whereas SWI-mIP yields systematic higher numbers of false positives. TP were lower for SWI than for T2* and IFM (78 vs 88-89). Both FN and FP were higher for SWI (FN: 57 vs 48-46, FP: 34 vs 16-9). Furthermore, ranges for TP, FN and FP were narrower for IFM than T2* (TP: 32 vs 54, FN: 32 vs 54, FP: 73 vs 100). Dice coefficients, given for each rater in Table <u>3</u>, were slightly higher for IFM than T2* and SWI-mIP (0.74 vs 0.69-0.61).

	То	tal num	ber		∑ТР			∑ FN			∑ FP			Dice Coe	f
	T2*	SWI- mIP	IFM	T2*	SWI- mIP	IFM									
CRA	63	70	82	51	42	73	84	93	62	12	28	9	0,52	0.41	0.67
Exp.Junior1	82	81	89	74	65	86	61	70	49	8	16	3	0,68	0.60	0.77
Exp.Senior1	132	113	107	99	78	95	36	57	40	33	35	12	0,74	0.63	0.79
Trained. Ing	100	115	101	83	82	92	52	53	43	17	33	9	0,71	0.66	0.78
Exp.Senior2	107	119	84	92	78	78	43	57	57	15	41	6	0,76	0.61	0.71
Exp.Junior2	213	268	181	105	99	105	30	36	30	108	169	76	0,6	0.49	0.66
Median	104	114	95	88	78	89	48	57	46	16	34	9	0.69	0.61	0.74
Min	63	70	82	51	42	73	30	36	30	8	16	3	0.52	0.41	0.66
Max	213	268	181	105	99	105	84	93	62	108	169	76	0.76	0.66	0.97

Table 3: Total number of detected CMBs and comparison with the reference: TP, FN, FP and Dice.

When comparing performances between raters, we note that two raters tend to underestimate the number of CMBs (CRA and Exp.Junior1) and one tends to largely overestimate it (Exp.junior2). Interestingly, this difference is lessened by the use of IFM with respect to the other two image types (total count range: 99 for IFM vs 150 for T2* and 198 for SWI-mIP).

In order to better understand the detection pattern between raters, ratings for definite CMBs were also analyzed. Detailed results are given in Table $\underline{4}$.

	_												Dias Coof					
	10	tal num	ber		∑ТР		Σ FN				∑ FP		L	Dice Coe	et			
	T2*	SWI- mIP	IFM	т2*	SWI- mIP		T2*	SWI- mIP	IFM	T2*	SWI- mIP	IFM	T2*	SWI- mIP	IFM			
CRA	56	54	66	47	38	62	59	68	44	9	16	4	0.58	0.48	0.72			
Exp.Junior1	72	73	81	67	60	78	39	46	28	5	13	3	0.75	0.67	0.83			
Exp.Senior1	87	74	88	81	66	84	25	40	22	6	8	4	0.84	0.73	0.87			
Trained. Ing	76	87	91	67	65	85	39	41	21	9	22	6	0.74	0.67	0.86			
Exp.Senior2	91	108	74	77	69	70	29	37	36	14	39	4	0.78	0.64	0.78			
Exp.Junior2	111	162	102	86	84	85	20	22	21	25	78	17	0.79	0.63	0.82			
Median	82	81	85	72	66	81	34	41	25	9	19	4	0.77	0.66	0.83			
Min	56	54	66	47	38	62	20	22	21	5	8	3	0.58	0.48	0.72			
Max	111	162	102	86	84	85	59	68	44	25	78	17	0.84	0.73	0.87			

Table 4: Total number of CMBs identified as "definite" and comparison with the reference.

Overall, the results are in accordance with Table <u>3</u>. More specifically, IFM yields a higher number of definite CMBs than the other two image types (81 vs 72 and 66 for T2* and SWI-mIP, respectively) and smaller number of FN (25 vs 34 and 41) and FP (4 vs 9 and 19). Value ranges follow the same trend (TP: 23 vs 39 and 16, FN: 23 vs 39 and 46, FP: 14 vs 20 and 70). Dice values for definite CMBs

were also higher for IFM than T2* and SWI-mIP (0.83 vs 0.77-0.66). IFM thus seems to mitigate inter-rater variability for definite lesions (range for total number: 36 vs 55 and 108).

Rating results: subject-type point of view

In order to evaluate the three image types with respect to their clinical usefulness, rating results were evaluated for each subgroup ("no CMB", "few CMBs", "numerous CMBs") (Table <u>5</u>).

			ΣTΡ			∑ FN			∑FP	
		T2*	SWI- mIP	IFM	T2*	SWI- mIP	IFM	T2*	SWI- mIP	IFM
C1	Median							2	2	0
G1 (N=4)	Min								0	0
(11-4)	I=4) Max					\sum		10	5	4
62	Median	4	3	4	9	9	8	4	5	1
G2 (N=5)	Min	3	2	2	4	7	6	0	3	0
(11-3)	Max	8	5	6	9	10	10	31	7	19
()	Median	82	76	85	41	48	38	13	27	7
G3 (N=6)	Min	48	38	70	22	27	23	5	12	2
(11-0)	Max	101	96	100	75	85	53	67	160	53

Table 5: Rating results for all detected CMBs for each subject group (see Table $\underline{8}$ in appendix 2 for more details).

The overall trend is confirmed for the subgroups, FPR being decreased by IFM with respect to $T2^*$ and SWI-mIP ((0 vs 2 and 2 for G1), (1 vs 4 and 5 G2) and (7 vs 13 and 27 for G3)), even if the performance is more balanced between methods for "no CMB" and "few CMBs" groups.

To investigate clinical relevance, image types were compared regarding to their ability to correctly classify the subjects in the three groups of interest. The number of correctly classified subjects for each rater and each image type is given in Table $\underline{6}$.

	(51 (N=4)	(52 (N=5	5)	(53 (N=6	5)		Total	
	T2*	SWI- mIP	IFM									
CRA	3	1	2	2	3	2	2	1	5	7	5	9
Exp.Junior1	3	3	4	2	2	2	4	3	5	9	8	11
Exp.Senior1	1	2	4	3	2	4	6	5	6	10	9	14
Trained. Ing	4	2	4	4	3	2	5	5	6	13	10	12
Exp.Senior2	3	4	4	2	2	2	6	5	5	11	11	11
Exp.Junior2	1	3	2	2	2	3	6	4	5	9	9	10
Median	3	2,5	4	2	2	2	5	4,5	5	9,5	9	11
Min	1	1	2	2	2	2	2	1	5	7	5	9
Max	4	4	4	4	3	4	6	5	6	13	11	14

Table 6: Number of correctly classified patients using the three types of images.

Overall T2* magnitude and IFM classify better than SWI-mIP (median value: G1: 3/4 and 4/4 vs 2.5/4, G2: 2/5 and 2/5 vs 2/5, G3: 5.5/6 and 5/6 vs 4.5/6). IFM yields more similar results between raters than T2* magnitude and SWI-mIP (ranges: G1: 2 vs 3 and 3, G2: 2 vs 2 and 1, G3: 1 vs 4 and 4).

Table <u>7</u> indicates recorded rating duration. Ratings from IFM took longer in most cases, but the relative difference decreased from participants with no CMBs to participants with numerous CMBs. In the worst case, it took only 1.2 times longer. Interestingly, for all image types, it took less time to do the rating for participants with few CMBs than those with no CMB.

	T2*	SWI- mIP	IFM	mean
G1 (N=4)	70	68	84	74
G2 (N=5)	58	47	54	53
G3 (N=6)	172	173	193	179
mean	100	96	110	

Table 7: Mean recorded rating durations by image type and subject-type (in seconds).

Discussion

We presented here a comparison of CMBs detection performance when using three different kinds of images built from the same 2D GRE T2* weighted dataset: T2* magnitude, SWI-mIP and IFM. Blind ratings by six raters were evaluated with respect to a reference built from a reliable consensus between two expert raters. Overall, 2D-dedicated phase processing yielding IFM proved a very promising tool to improve CMB detection in clinical setting. In fact, it yielded increased sensitivity and decreased FPR compared to T2* magnitude and SWI-mIP images for lesion detection. Furthermore, IFM yielded less inter-rater variability when classifying patients with numerous lesions than both other methods, with only a slight increase in rating duration.

One of the main novelties of our work was to compare between ratings performed on images obtained from the same 2D acquisition. Previous studies (Vernooij et al. 2008) compared 2D T2* magnitude images and 3D SWI; the differences that was obtained in this study may in fact be mainly due to the differences between 2D and 3D acquisitions. Using a unique acquisition was motivated by the fact that 2D GRE multi-slice sequences are more common than 3D multi-echo GRE T2* in large multi-center

clinical research studies. IFM thus proved an efficient mean to improve CMBs detection. The method we used here, 2DHF, removes 2D acquisition and / or reconstruction artifacts from phase images while keeping fine details with limited border effects.

False positives in CMB detection can be explained by CMBs mimics, which have similar shape and signal properties.

The most frequent source of false positives is linked with blood vessels when not fully embedded in the acquired slice. In fact, when blood vessels are really perpendicular to acquisition plane, they will appear as round hyposignal. In some cases, SWI-mIP may help to differentiate these vascular-related mimics as the projection makes it possible to highlight the 3D tubular shape, as illustrated in Figure <u>3</u>. Less frequent false positives originate from susceptibility artifacts and Partial Volume Effect (PVE). PVE-related mimics are more likely to occur adjacent to the petrous temporal bones, para-nasal sinuses, frontal bones, orbit and occipital bone (Werring 2011; S. M. F. Gregoire 2014; Greenberg et al. 2009). Experienced raters seem to better distinguish between PVE-related mimics and CMBs as they rely more on anatomical criteria.

Figure 3 here

Figure 3: Example of FPs detected on T2*-magnitude image; these two hypointensities, pointed by blue arrows, were recognized as vascular-related mimics on SWI-mIP image because of their tubular shape.

Although the use of SWI with 3D-acquisitions is known to increase the contrast of CMBs, allowing to detect smaller CMBs, here SWI yielded increased FPR on 2D acquisitions. In fact, SWI may enhance flow voids from small blood vessels and hyposignal artifact, thus creating new mimics. Thus, the increased sensitivity with SWI is balanced by a higher FPR. Moreover, the blooming effect is emphasized by SWI compared to magnitude images and could merge close CMBs. Finally, high pass filtering technique has been proven sub-optimal for background field removal, crucial for SWI (Kaaouana et al. 2015). This could yield an enhancement of some artifactual voxels and increased the FPR.

Undetected CMBs are predominantly small lesions with low contrast with respect to their background. The criterion based on how much of the CMB is embedded in the parenchyma varies between authors and may lead to miss CMBs very close to sulci. Examples of undetected CMBs are illustrated in Figure $\underline{4}$.

Figure 4a and 4b here

Figure 4: Example of undetected CMBs due to its low contrast (a) and/or its distance to sulci (b).

The efficient calculation of IFM with the 2DHF method requires expressing boundary conditions to define the "internal" region of interest. These boundary conditions are derived from a mask of the region of interest, calculated using SPM (Statistical Parametric Mapping) software as described in (Kaaouana et al. 2015), and named the brain mask. However, the border of the brain mask co-localizes with areas of strong susceptibility gradients, thus leading to potentially strong border effects. To reduce these border effects, the brain mask was eroded. Theoretically, this may lead to miss little areas of the cortex, and thus cortical CMBs, as shown in the example in Figure 5. The use of both IFM and T2* magnitude images may help solve this issue for CMB detection.

Figure 5 here

Figure 5: CMB on the outer cortical part not visible on IFM; T2*-magnitude image shows two lesions (a spread lesion in the occipital lobe and a CMB (red arrow)). The hemorrhage was still seen in the IFM while the CMB disappeared due to masking operation.

QSM technique was not considered in this study. In fact, the dipole inversion underlying QSM is intrinsically three dimensional and thus strong anisotropic resolution may lead to large error propagation into resulting QSM maps. Moreover, regularization parameter setting is a challenging issue for multi-center data. QSM requires further investigation and validation and clinicians may need more training to interpret resulting maps.

Similar to SWI, IFM enhances the contrast of paramagnetic structures (Figure <u>2</u>), and thus increases sensitivity with respect to T2*-magnitude images. However, compared to SWI, IFM further yields a magnetic signature of CMBs. In fact, these inclusions behave like small magnetic dipoles and thus create magnetic field patterns similar to those of dipoles; this dipolar magnetic field appears as a ring-like effect in the axial plane in IFM. The sign pattern depends on the lesion susceptibility class (paramagnetic or diamagnetic) and allows to discriminate between CMBs and cerebral micro-calcifications related mimics (Kaaouana et al. 2015). Overall, IFM thus improve sensitivity (with respect to magnitude image) and decrease FPR (with respect to SWI-mIP). This results in a better characterization of subjects between "few CMBs" and "numerous CMBs".

Sensitivity and FPR of CMB detection appeared to vary between raters. Three types of rater behaviors were noted: two raters identified less CMBs on all image types and thus tended to under-rate (CRA and Exp.Junior1); one rater largely over-rated (Exp.Junior2); the last three raters had a similar tendency for medium rating (Trained.Ing and the two Exp.Seniors). For the two "under-raters", IFM was more sensitive and more specific than T2* magnitude and SWI-mIP. By contrast, for the "over-

rater", sensitivity was very high for all image types, but most FPs were identified on SWI-mIP and FPR was twice better for IFM than T2* magnitude and SWI-mIP. For the most experienced raters, all image types were comparable regarding sensitivity but IFM shows lower FPR.

IFM proved to yield only a slight increase in rating duration, even though it was a new image type for all raters. Rating duration may be reduced by making a better use of the magnetic signature in the visualization tool.

Although studies on CMBs are becoming more common, some ambiguity remains on their rating leading in low inter-rater reproducibility. In fact, the main reasons of between-raters discrepancy are low contrast, distance with respect to sulci and lesion size. Better integrating new neuroimaging tools is likely to lead to considerable improvements with respect to these issues.

For reference building-up, consensus was obtained with a specific scoring rule, in order to take into account the intrinsic variability of CMB detection (definite and possible CMBs). In fact, although the two observers reassessed the CMBs by considering all image types simultaneously, agreement was not perfect and a few cases of non-negligible disagreement were noticed. Even though relying on a third observer or consensus meetings may have been more standard approaches, both may suffer from subjective bias. whereas approach considered both observer equally. our Two visual scales have been proposed, MARS (The Microbleed Anatomical Rating Scale) (S. M. Gregoire et al. 2009) and BOMBS (Brain Observer Microbleed Scale) (Charlotte Cordonnier et al. 2009). These scales were designed for clinical practice on T2* GRE weighted images and aimed at characterizing the number of CMBs and their distribution in the brain, as the clinical relevance of CMBs has been shown to be related with their localization. Here, a specific GUI was used to record the coordinates of each identified lesion allowing more accurate analysis of agreement or discrepancy cases. Moreover, rating results are embedded within an image with voxels labeled as "definite CMBs" and "possible CMBs" that can be combined either with a registered atlas or with a segmentation method to create an automatic report corresponding to the rating scales.

In this study, we have shown that IFM appears as an interesting add-on to T2*-magnitude image for the detection of CMBs. As expected, it allows discriminating mimics from real CMBs, visible "ring like" effects making it more specific in deep white and grey matter. On the contrary, T2*-magnitude image only and SWI-mIP seemed to increase false positives detection. IFM offers a simple and practical solution to assess the presence, number and distribution of CMBs on standard clinical multi-center dataset. Further clinical studies on more subjects would help better assess the advantages of each type of images with respect to clinical usefulness, together with histological studies in order to infer the physical meaning of the magnetic signature. Finally, a comparison on 3D isotropic datasets would allow a better assessment of advantages of IFM with respect to SWI when these datasets are available.

ACKNOWLEDGMENTS

The research leading to these results has received funding from the program "Investissements d'avenir" ANR-10-IAIHU-06 The Memento study is undertaken through the sponsorship of "Bordeaux CHU" and the financial support of "Fondation Plan Alzheimer". The funding sources had no role in the design and conduct of the study; collection, management, analysis, and interpretation of the data; preparation, review, or approval of the manuscript; and decision to submit the manuscript for publication.

Appendix

Appendix 1: Pilot experiment

A pilot experiment was first carried-out in order to evaluate the experiment settings: number of subjects, image types and the specifically designed Graphical User Interface (GUI) built with GUIDE in MATLAB. This was conducted by an experienced neuroradiologist who selected the image types to be considered. Possible image types included: T2* magnitude, IFM and SWI minimum intensity projection (mIP) on n slices (n=[2,3,4]). 15 subjects proved feasible and T2* magnitude, SWI-mIP on three slices (slab thickness of 12mm) and IFM were kept for the comparison experiments and the GUI was finalized as in Figure <u>6</u>. This evaluation GUI allows for displaying the overall 45 images, randomized on subjects and image types in order not to bias the comparison.

Figure 6a and 6b here (a) (b)

Figure 6: (a) Evaluation GUI when IFM (on the left) is displayed (Magnitude image is on the right) and (b) when SWI-mIP is displayed.

Appendix 2

Table <u>8</u> presents the rating results for all detected CMBs for each subject group (details of Table <u>5</u>).

		G1 (N=4)						G2 (N=5)			(~					G3 (N=6)				
		∑ FP			<u>Σ</u> ΤΡ			∑ FN			∑ FP			Σ ΤΡ			∑ FN			∑ FP	
	T2*	SWI-mIP	IFM	T2*	SWI-mIP	IFM	T2*	SWI-mIP	IFM	T2*	SWI-mIP	IFM	T2*	SWI-mIP	IFM	T2*	SWI-mIP	IFM	T2*	SWI-mIP	IFM
CRA	2	5	3	3	4	3	9	8	9	5	7	1	48	38	70	75	85	53	5	16	5
Exp.Junior1	1	1	0	4	3	3	8	9	9	1	3	0	70	62	83	53	61	40	6	12	3
Exp.Senior1	3	2	0	3	3	6	9	9	6	2	6	1	96	75	89	27	48	34	28	27	11
Trained. Ing	0	2	0	8	5	5	4	7	7	6	4	1	75	77	87	48	46	36	11	27	8
Exp.Senior2	1	0	0	3	2	2	9	10	10	0	4	4	89	76	76	34	47	47	14	37	2
Exp.Junior2	10	2	4	4	3	5	8	9	7	31	7	19	101	96	96	22	27	23	67	160	53
Median	2	2	0	4	3	4	9	9	8	4	5	1	82	76	76	41	48	38	13	27	7
Min	0	0	0	3	2	2	4	7	6	0	3	0	48	38	38	22	27	23	5	12	2
Max	10	5	4	8	5	6	9	10	10	31	7	19	101	96	96	75	85	53	67	160	53
							(5													

Table 8: Rating results for all detected CMBs for each subject group (details of Table <u>5</u>).

References

- Charidimou, Andreas, Clare Shakeshaft, and David J. Werring. 2012. "Cerebral Microbleeds on Magnetic Resonance Imaging and Anticoagulant-Associated Intracerebral Hemorrhage Risk." *Frontiers in Neurology* 3 (September). doi:10.3389/fneur.2012.00133.
- Chene, Genevieve, Pierre-Jean Ousset, Florence Pasquier, Jean-Francois Dartigues, Audrey Gabelle, Jacques Hugon, Frederic Blanc, et al. 2014. "MEMENTO: A NATIONAL COHORT ON DETERMINANTS AND BIOMARKERS OF ALZHEIMER'S DISEASE AND ASSOCIATED DISORDERS." *Alzheimer's & Dementia: The Journal of the Alzheimer's Association* 10 (4): P814. doi:10.1016/j.jalz.2014.05.1600.
- Cheng, Ah-Ling, Saima Batool, Cheryl R. McCreary, M. L. Lauzon, Richard Frayne, Mayank Goyal, and Eric E. Smith. 2013. "Susceptibility-Weighted Imaging Is More Reliable than T2*-Weighted Gradient-Recalled Echo MRI for Detecting Microbleeds." *Stroke; a Journal of Cerebral Circulation* 44 (10): 2782–86. doi:10.1161/STROKEAHA.113.002267.
- Conijn, M. A., M. I. Geerlings, G.-J. Biessels, T. Takahara, T. D. Witkamp, J. J. M. Zwanenburg, P. R. Luijten, and J. Hendrikse. 2011. "Cerebral Microbleeds on MR Imaging: Comparison between 1.5 and 7T." AJNR. American Journal of Neuroradiology 32 (6): 1043–49. doi:10.3174/ajnr.A2450.
- Cordonnier. 2011. "Brain Microbleeds: More Evidence, but Still a Clinical Dilemma." *Curr. Opin. Neurol.* 24 (1): 69–74. doi:10.1097/WCO.0b013e328341f8c0.
- Cordonnier, C., W. M. van der Flier, J. D. Sluimer, D. Leys, F. Barkhof, and P. Scheltens. 2006. "Prevalence and Severity of Microbleeds in a Memory Clinic Setting." *Neurology* 66 (9): 1356–60. doi:10.1212/01.wnl.0000210535.20297.ae.
- Cordonnier, Charlotte, Gillian M. Potter, Caroline A. Jackson, Fergus Doubal, Sarah Keir, Cathie L. M. Sudlow, Joanna M. Wardlaw, and Rustam Al-Shahi Salman. 2009. "Improving Interrater Agreement about Brain Microbleeds: Development of the Brain Observer MicroBleed Scale (BOMBS)." Stroke; a Journal of Cerebral Circulation 40 (1): 94–99. doi:10.1161/STROKEAHA.108.526996.
- de Bresser, J., M. Brundel, M. M. Conijn, J. J. van Dillen, M. I. Geerlings, M. A. Viergever, P. R. Luijten, and G. J. Biessels. 2013. "Visual Cerebral Microbleed Detection on 7T MR Imaging: Reliability and Effects of Image Processing." *AJNR. American Journal of Neuroradiology* 34 (6): E61-64. doi:10.3174/ajnr.A2960.
- Goos, Jeroen D C, Wiesje M van der Flier, Dirk L Knol, Petra J W Pouwels, Philip Scheltens, Frederik Barkhof, and Mike P Wattjes. 2011. "Clinical Relevance of Improved Microbleed Detection by Susceptibility-Weighted Magnetic Resonance Imaging." *Stroke; a Journal of Cerebral Circulation* 42 (7): 1894–1900. doi:10.1161/STROKEAHA.110.599837.
- Greenberg, Steven M, Meike W Vernooij, Charlotte Cordonnier, Anand Viswanathan, Rustam Al-Shahi Salman, Steven Warach, Lenore J Launer, Mark A Van Buchem, and Monique Mb Breteler. 2009. "Cerebral Microbleeds: A Guide to Detection and Interpretation." *Lancet Neurology* 8 (2): 165–74. doi:10.1016/S1474-4422(09)70013-4.
- Gregoire, S M, U J Chaudhary, M M Brown, T A Yousry, C Kallis, H R Jager, and D J Werring. 2009. "The Microbleed Anatomical Rating Scale (MARS): Reliability of a Tool to Map Brain Microbleeds" 73 (21): 1759–1766. doi:10.1212/WNL.0b013e3181c34a7d.
- Gregoire, S. M. F. 2014. "Cerebral Microbleeds as a Marker of Small Vessel Disease: New Insights from Neuro-Imaging and Clinical Studies in Stroke Patients." Doctoral, UCL (University College London). http://discovery.ucl.ac.uk/1437813/.
- Guo, L F, J Geng, M H Qiu, C H Mao, C Liu, and L Cui. 2013. "Quantification of Phase Values of Cerebral Microbleeds in Hypertensive Patients Using ESWAN MRI." *Clinical Neuroradiology* 23 (3): 197–205. doi:10.1007/s00062-012-0196-4.
- Haacke, E. M, S. Mittal, Z. Wu, J. Neelavalli, and Y. -C.n Cheng. 2009. "Susceptibility-Weighted Imaging: Technical Aspects and Clinical Applications, Part 1" 30 (1): 19–30. doi:10.3174/ajnr.A1400.

- Haacke, E. Mark, and Jurgen R. Reichenbach. 2011. *Susceptibility Weighted Imaging in MRI: Basic Concepts and Clinical Applications*. 1sted. Wiley-Blackwell (an imprint of John Wiley & Sons Ltd).
- Hilal, Saima, Monica Saini, Chuen Seng Tan, Joseree A. Catindig, Way Inn Koay, Wiro J. Niessen, Henri A. Vrooman, et al. 2014. "Cerebral Microbleeds and Cognition: The Epidemiology of Dementia in Singapore Study." *Alzheimer Disease and Associated Disorders* 28 (2): 106–12. doi:10.1097/WAD.00000000000015.
- Kaaouana, Takoua, Ludovic de Rochefort, Thomas Samaille, Nathalie Thiery, Carole Dufouil, Christine Delmaire, Didier Dormont, and Marie Chupin. 2015. "2D Harmonic Filtering of MR Phase Images in Multicenter Clinical Setting: Toward a Magnetic Signature of Cerebral Microbleeds." *NeuroImage* 104 (January): 287–300. doi:10.1016/j.neuroimage.2014.08.024.
- Klohs, Jan, Andreas Deistung, Ferdinand Schweser, Joanes Grandjean, Marco Dominietto, Conny Waschkies, Roger M Nitsch, Irene Knuesel, Jurgen R Reichenbach, and Markus Rudin. 2011.
 "Detection of Cerebral Microbleeds with Quantitative Susceptibility Mapping in the ArcAbeta Mouse Model of Cerebral Amyloidosis." J Cereb Blood Flow Metab 31 (12): 2282–92. doi:10.1038/jcbfm.2011.118.
- Lee, S. H., H. J. Bae, S. J. Kwon, H. Kim, Y. H. Kim, B. W. Yoon, and J. K. Roh. 2004. "Cerebral Microbleeds Are Regionally Associated with Intracerebral Hemorrhage." *Neurology* 62 (1): 72–76.
- Liu, Tian, Krishna Surapaneni, Min Lou, Liuquan Cheng, Pascal Spincemaille, and Yi Wang. 2012. "Cerebral Microbleeds: Burden Assessment by Using Quantitative Susceptibility Mapping." *Radiology* 262 (1): 269–78. doi:10.1148/radiol.11110251.
- McAuley, Grant, Matthew Schrag, Pal Sipos, Shu-Wei Sun, Andre Obenaus, Jaladhar Neelavalli, E. Mark Haacke, Barbara Holshouser, Ramona Madacsi, and Wolff Kirsch. 2010.
 "Quantification of Punctate Iron Sources Using Magnetic Resonance Phase." *Magnetic Resonance in Medicine* 63 (1): 106–115. doi:10.1002/mrm.22185.
- Naka, Hiromitsu, Eiichi Nomura, Shinichi Wakabayashi, Hiroshi Kajikawa, Tatsuo Kohriyama, Yasuyo Mimori, Shigenobu Nakamura, and Masayasu Matsumoto. 2004. "Frequency of Asymptomatic Microbleeds on T2*-Weighted MR Images of Patients with Recurrent Stroke: Association with Combination of Stroke Subtypes and Leukoaraiosis." *AJNR. American Journal of Neuroradiology* 25 (5): 714–19.
- Nandigam, R N K, A Viswanathan, P Delgado, M E Skehan, E E Smith, J Rosand, S M Greenberg, and B C Dickerson. 2009. "MR Imaging Detection of Cerebral Microbleeds: Effect of Susceptibility-Weighted Imaging, Section Thickness, and Field Strength." AJNR. American Journal of Neuroradiology 30 (2): 338–43. doi:10.3174/ajnr.A1355.
- Park, Jae-Hyun, Sang Won Seo, Changsoo Kim, Geon Ha Kim, Hyun Jin Noh, Sung Tae Kim, Ki-Chang Kwak, et al. 2013. "Pathogenesis of Cerebral Microbleeds: In Vivo Imaging of Amyloid and Subcortical Ischemic Small Vessel Disease in 226 Individuals with Cognitive Impairment." Annals of Neurology 73 (5): 584–93. doi:10.1002/ana.23845.
- Reichenbach, J R, R Venkatesan, D J Schillinger, D K Kido, and E M Haacke. 1997. "Small Vessels in the Human Brain: MR Venography with Deoxyhemoglobin as an Intrinsic Contrast Agent." *Radiology* 204 (1): 272–77. doi:10.1148/radiology.204.1.9205259.
- Song, Moon-Ho, S Napel, N J Pelc, and G H Glover. 1995. "Phase Unwrapping of MR Phase Images Using Poisson Equation." *IEEE Trans Image Process* 4 (5): 667–76. doi:10.1109/83.382500.
- Tsushima, Yoshito, Jun Aoki, and Keigo Endo. 2003. "Brain Microhemorrhages Detected on T2*-Weighted Gradient-Echo MR Images." *AJNR. American Journal of Neuroradiology* 24 (1): 88–96.
- Vernooij, Meike W., M. Arfan Ikram, Piotr A. Wielopolski, Gabriel P. Krestin, Monique M. B. Breteler, and Aad van der Lugt. 2008. "Cerebral Microbleeds: Accelerated 3D T2*-Weighted GRE MR Imaging versus Conventional 2D T2*-Weighted GRE MR Imaging for Detection." *Radiology* 248 (1): 272–77. doi:10.1148/radiol.2481071158.
- Werring, David J. 2011. *Cerebral Microbleeds: Pathophysiology to Clinical Practice*. Cambridge University Press.
- Yamada, N, S Imakita, T Sakuma, and M Takamiya. 1996. "Intracranial Calcification on Gradient-Echo Phase Image: Depiction of Diamagnetic Susceptibility." *Radiology* 198 (1): 171–78.

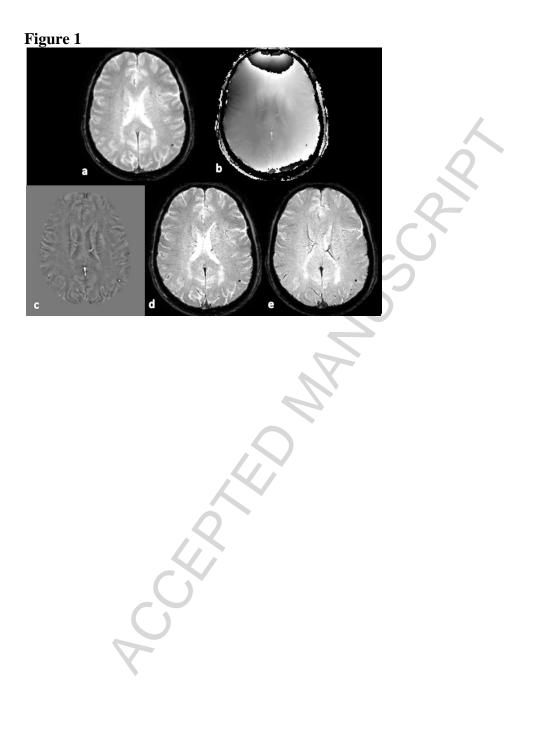

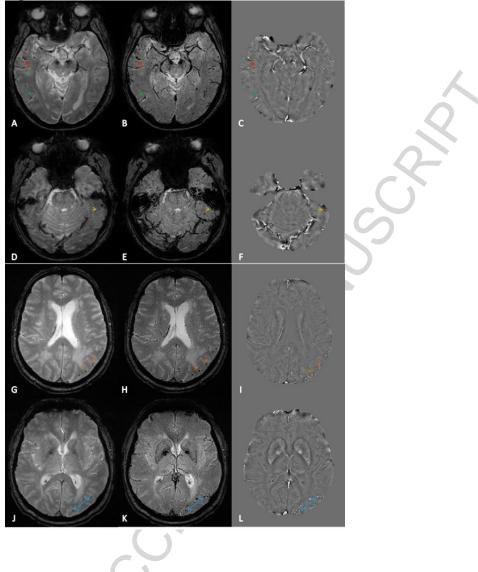

Figure 2

Figure 3

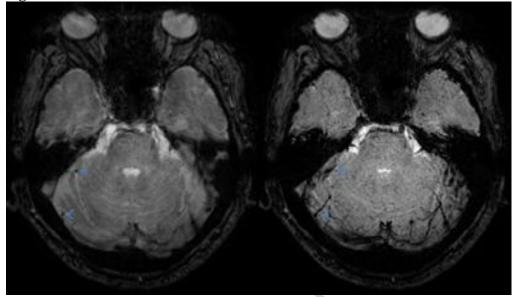

Figure 4a

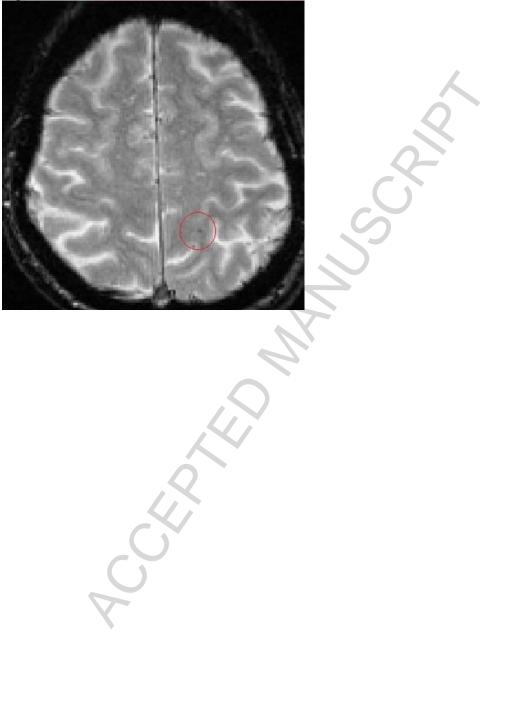

Figure 4b

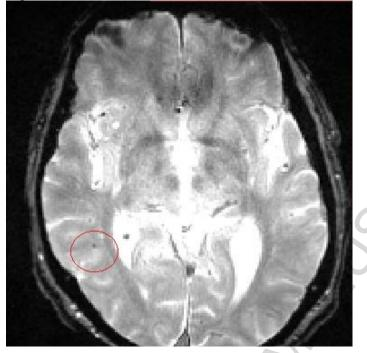

Figure 5

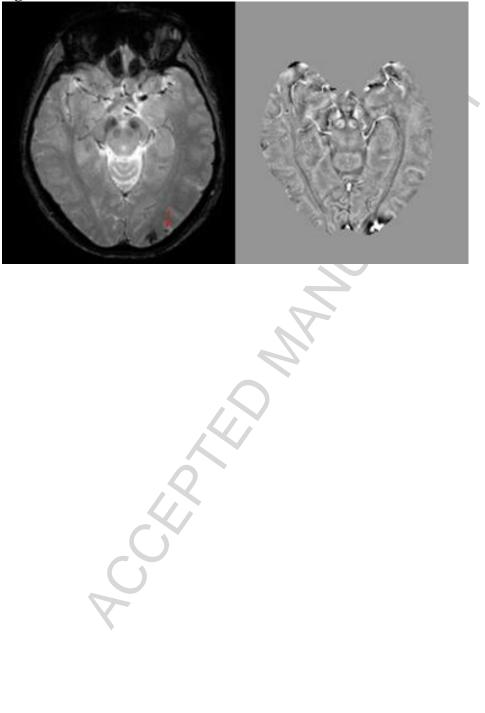

Figure 6a

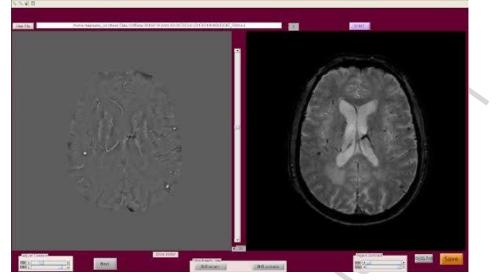

A CLER MAR

Figure 6b

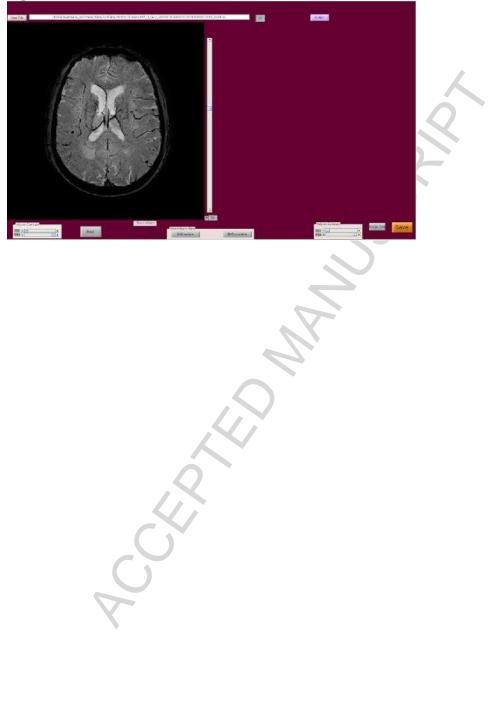

Highlights

- We introduce an evaluation of phase-contrast for CMBs detection in clinical setting.
- Comparison included T2* magnitude, SWI-mIP and IFM images using a specific GUI.
- Rating results showed an improved sensitivity of IFM compared to T2*and SWI-mIP.
- A decreased false positive rate with IFM with respect to T2*and SWI-mIP was proved.
- We demonstrate a decreased inter-rater variability with IFM.

Stranger Str